1.

Urinary Bladder of Boar

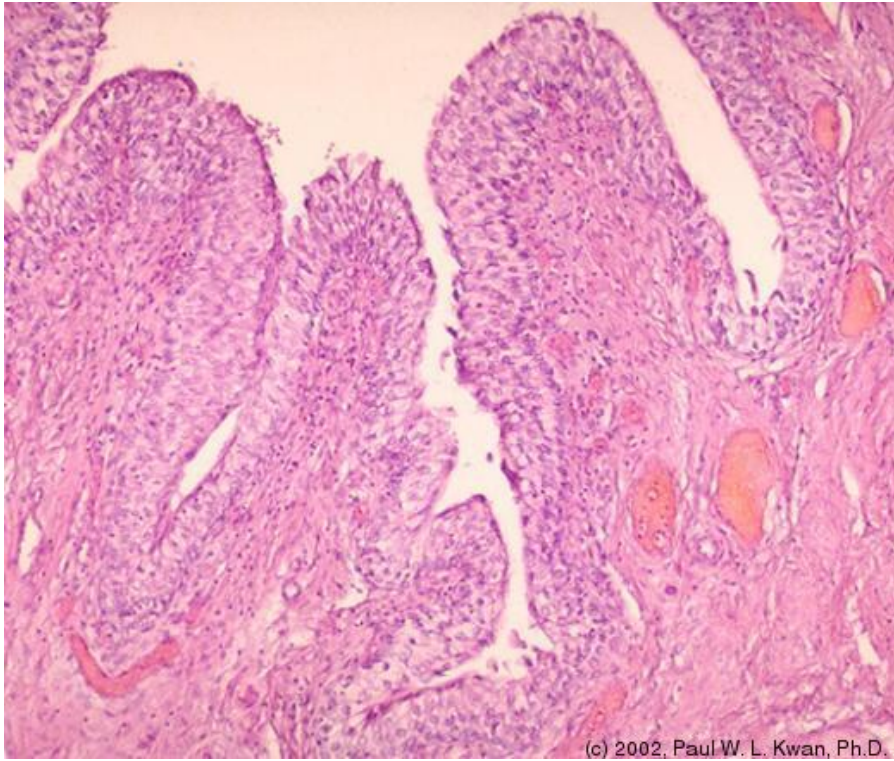

2.

Urinary Bladder of Boar



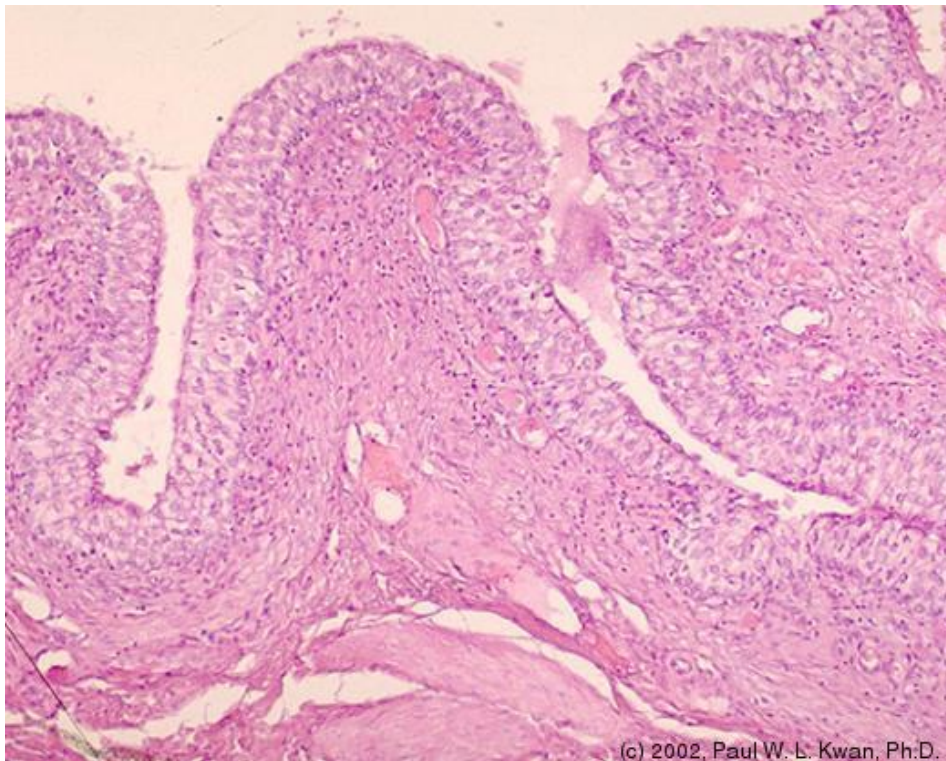

3. Transitional Epithelium in the Urinary Bladder of Boar



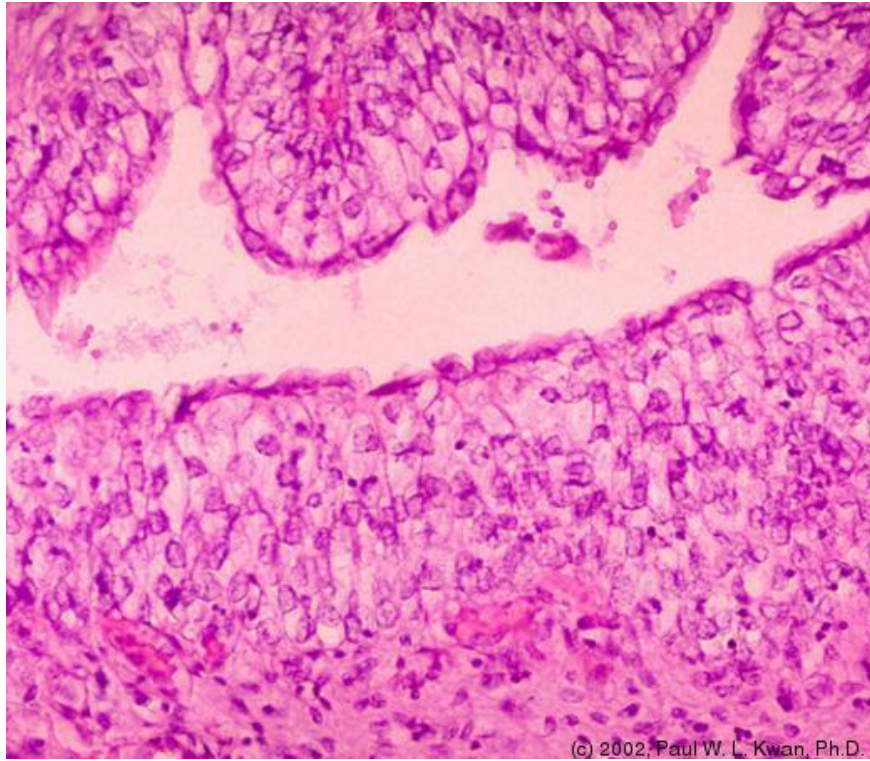

4. Transitional Epithelium in the Urinary Bladder of Boar at Hi...



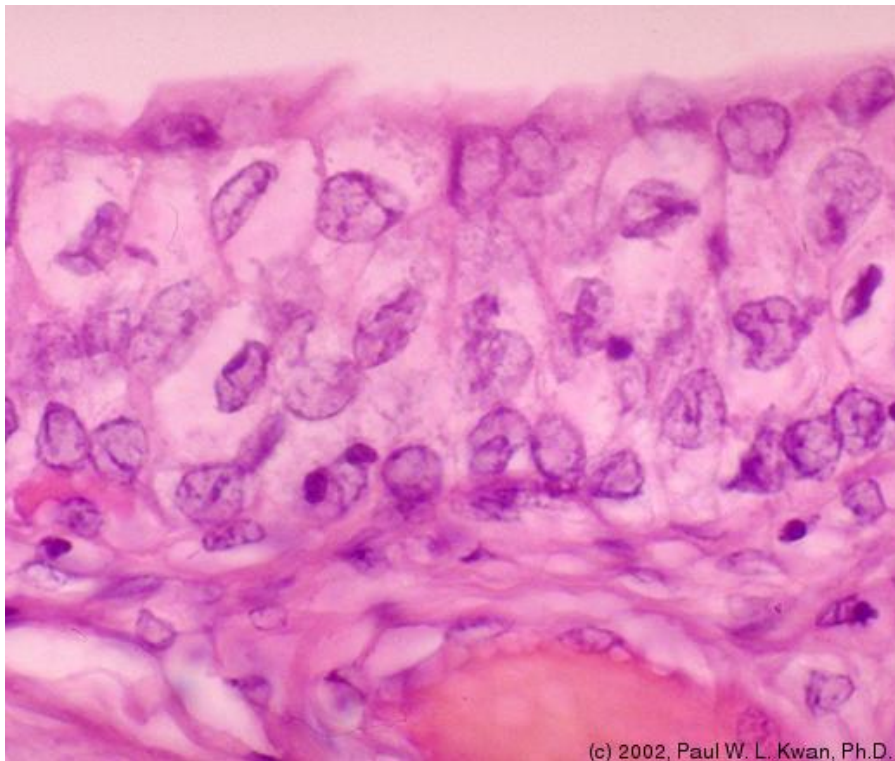

5. Mucous Glands in Horse Renal Pelvis



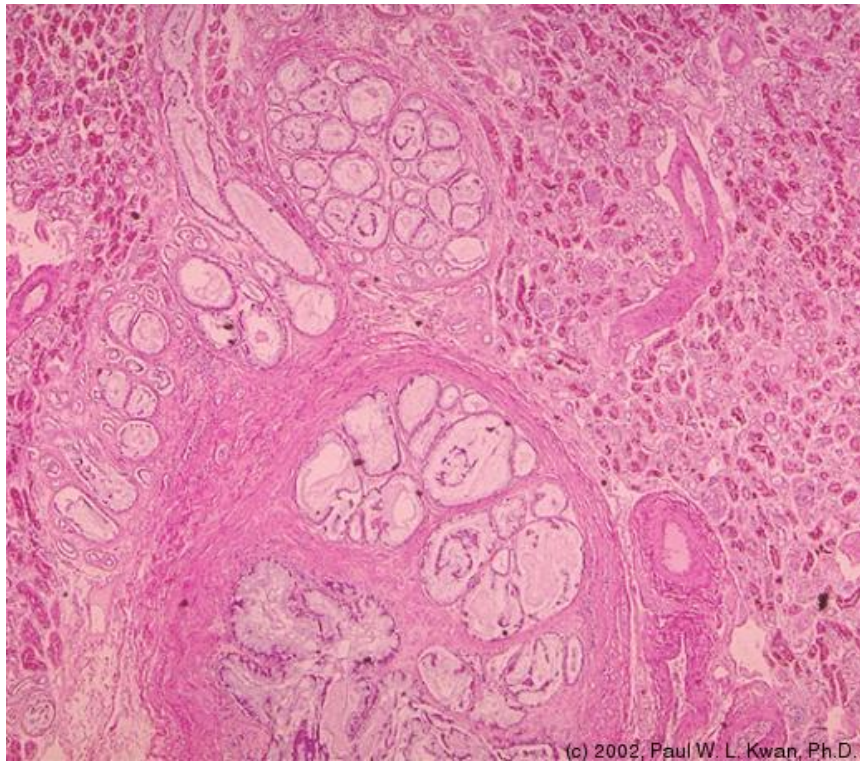

6. Mucous Glands in Horse Kidney



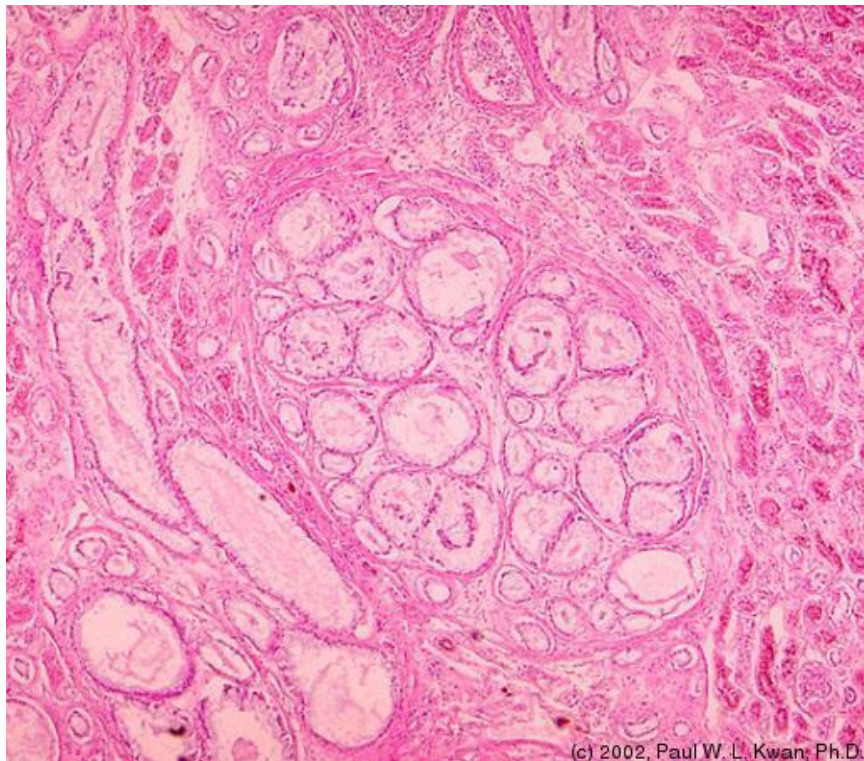

7. Glomerulus in the kidney of a golden retriever



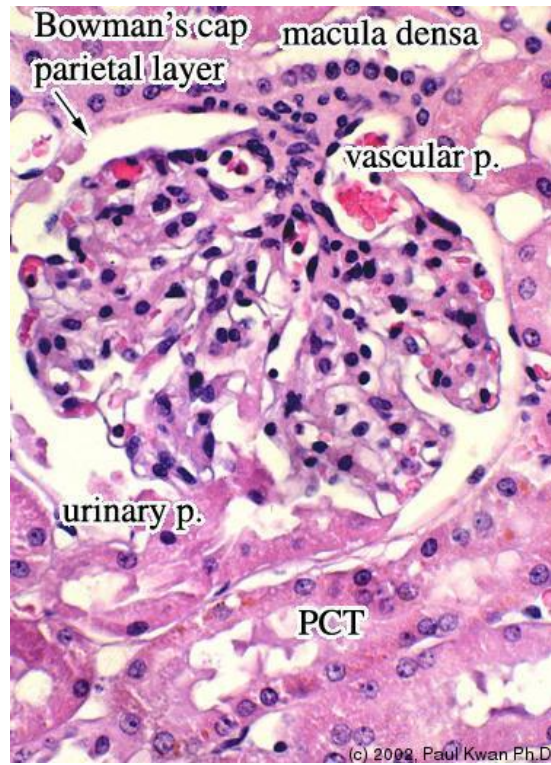

8. Papillary ducts in the renal medulla of a dog.



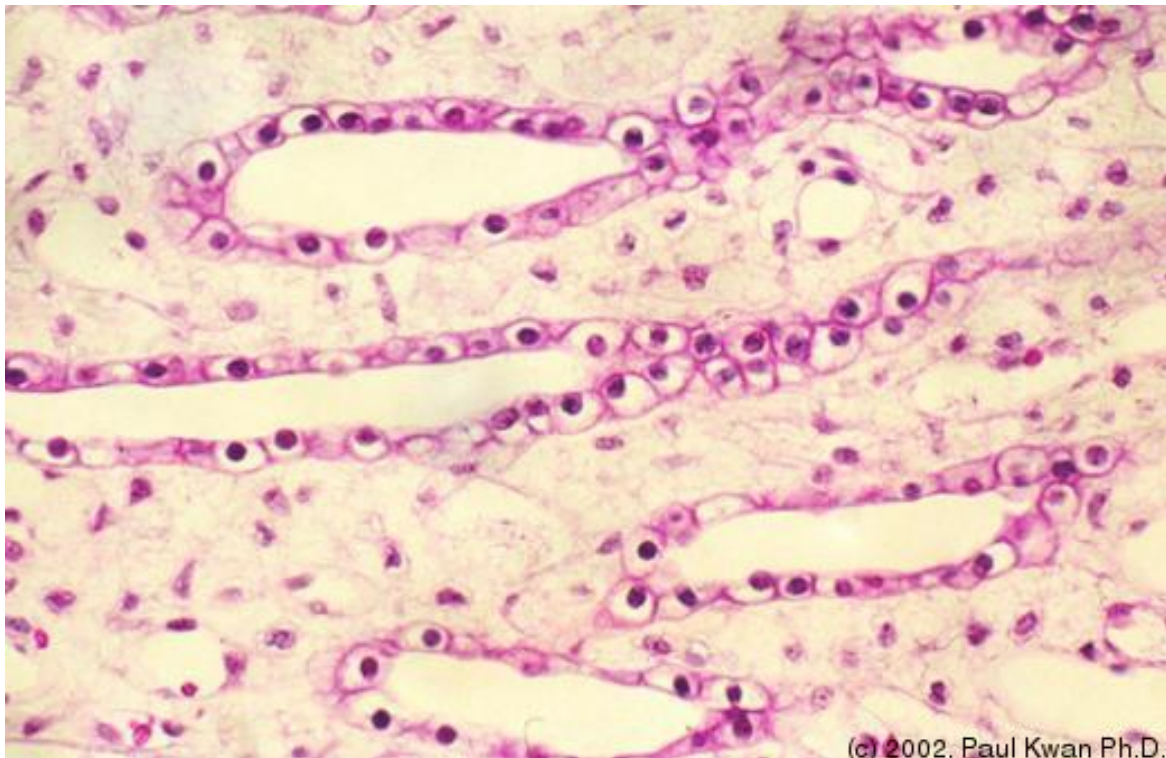

9. Glomerulus, Convoluted tubules and Blood Vessels



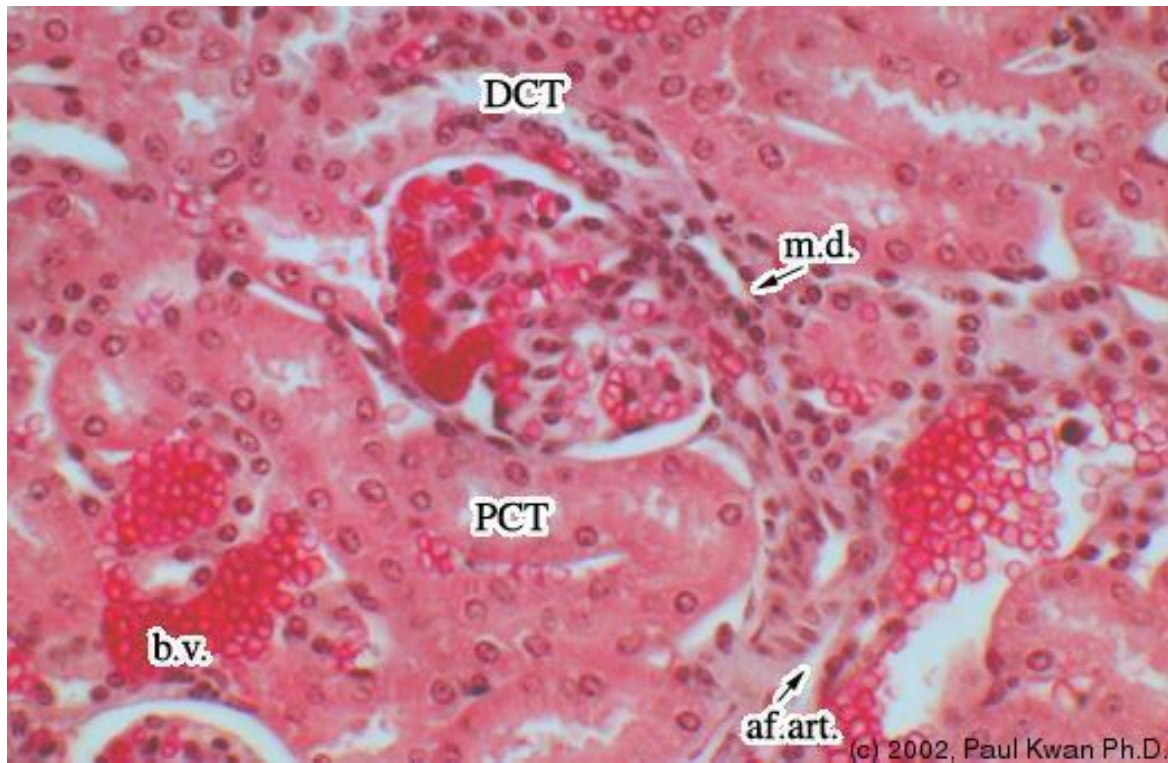

10. Glomerulus with vascular and urinary poles.



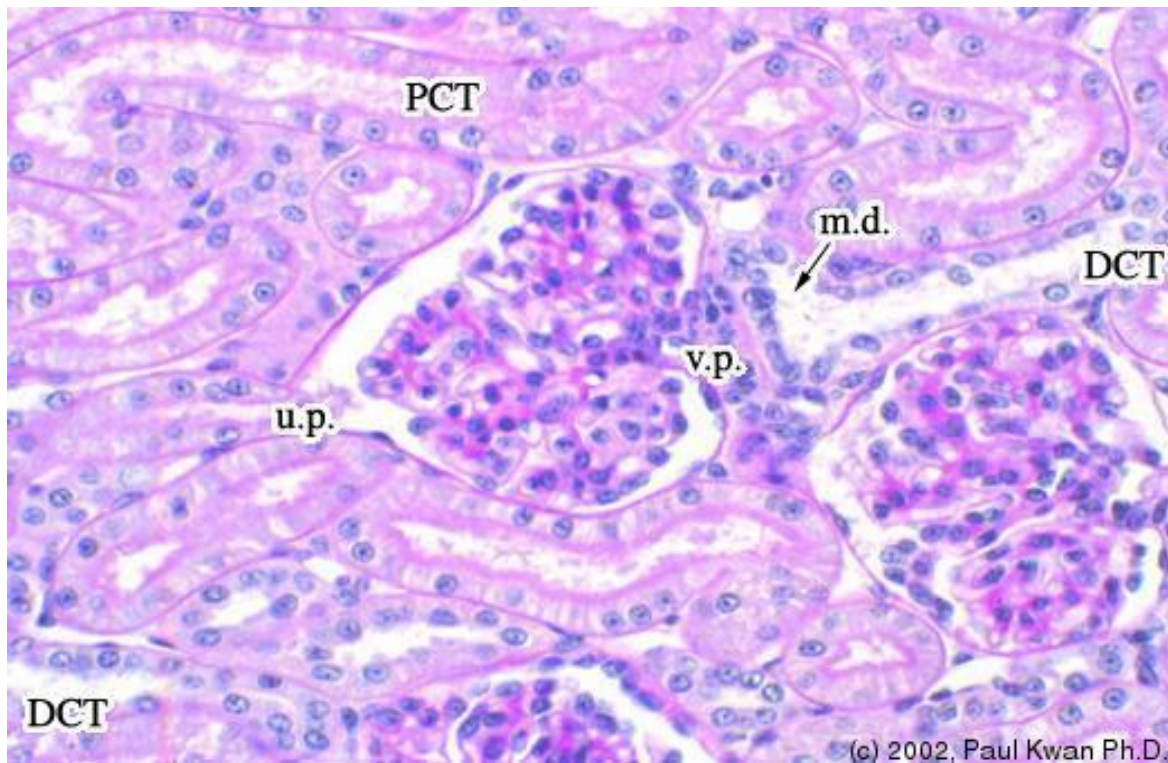

11. Cortex of feline kidney.



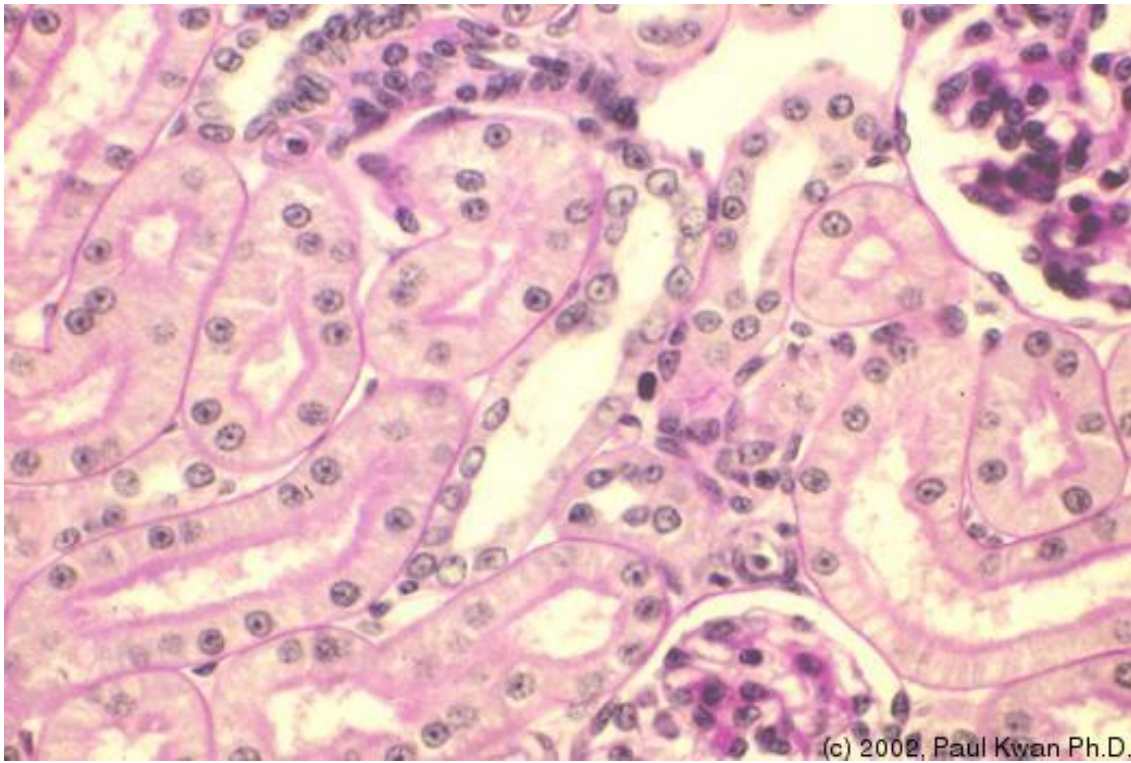

12. Kidney medulla with collecting ducts.



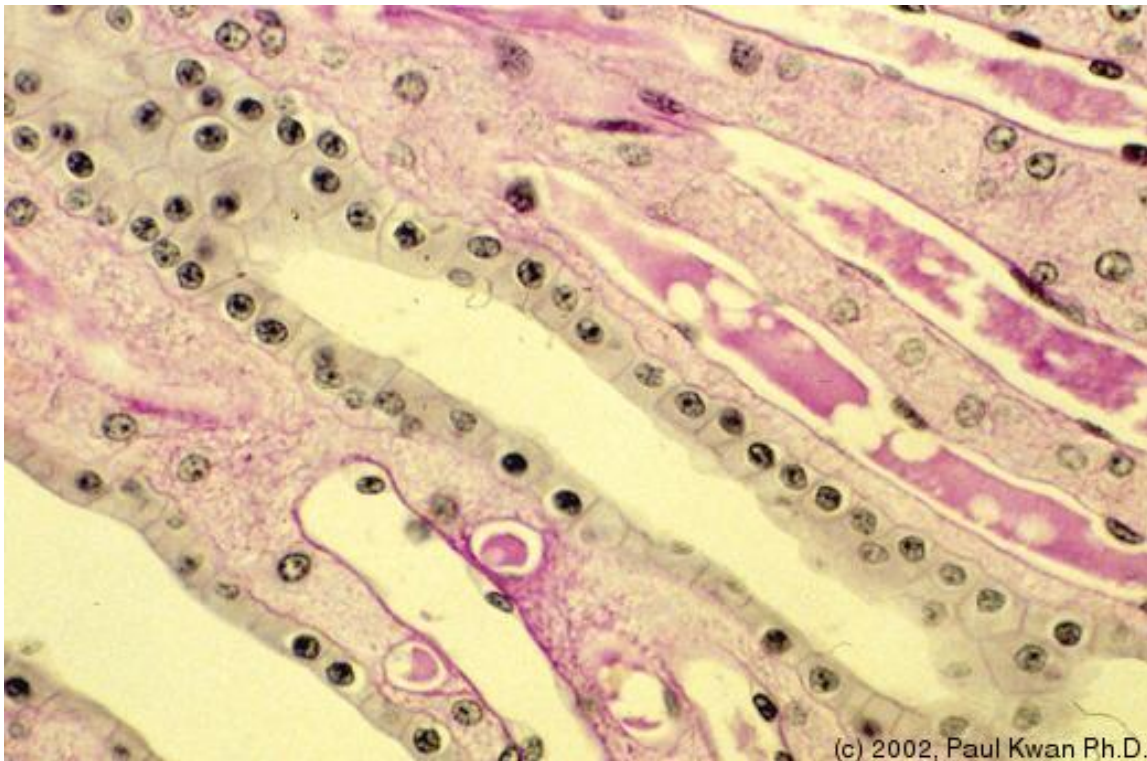

13. Collecting ducts in kidney medulla.



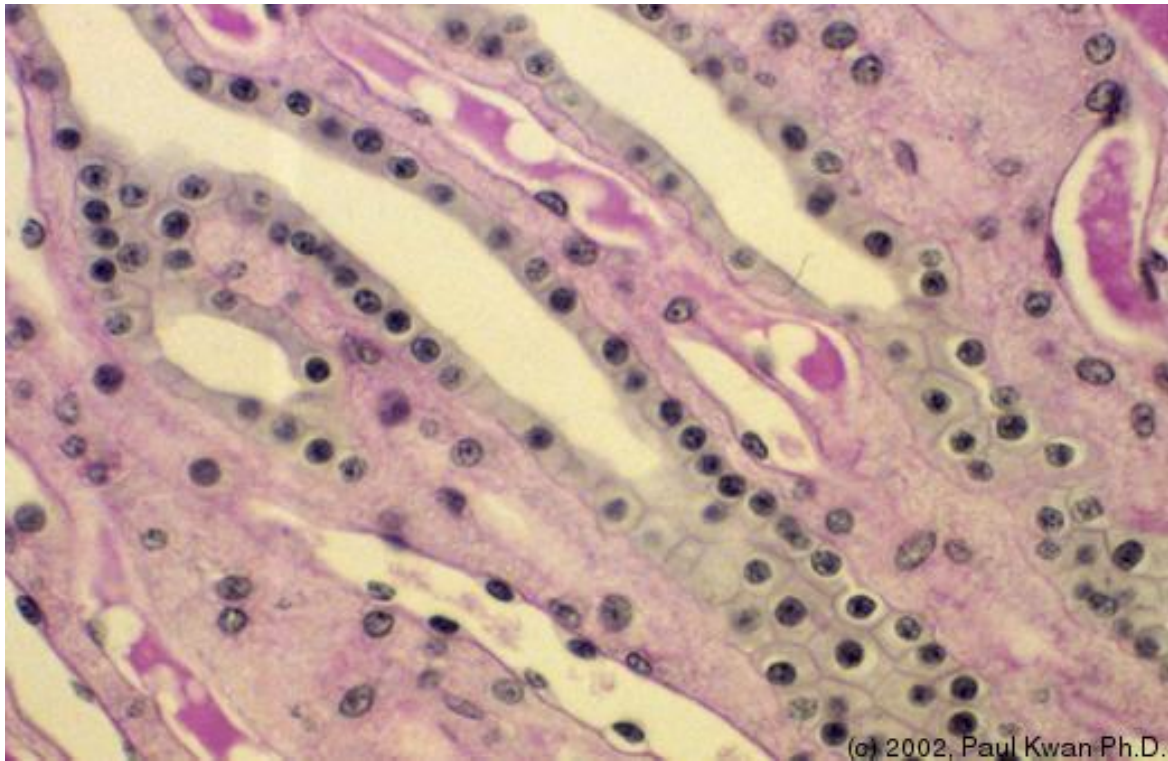

14. Medulla of the kidney with collecting ducts.



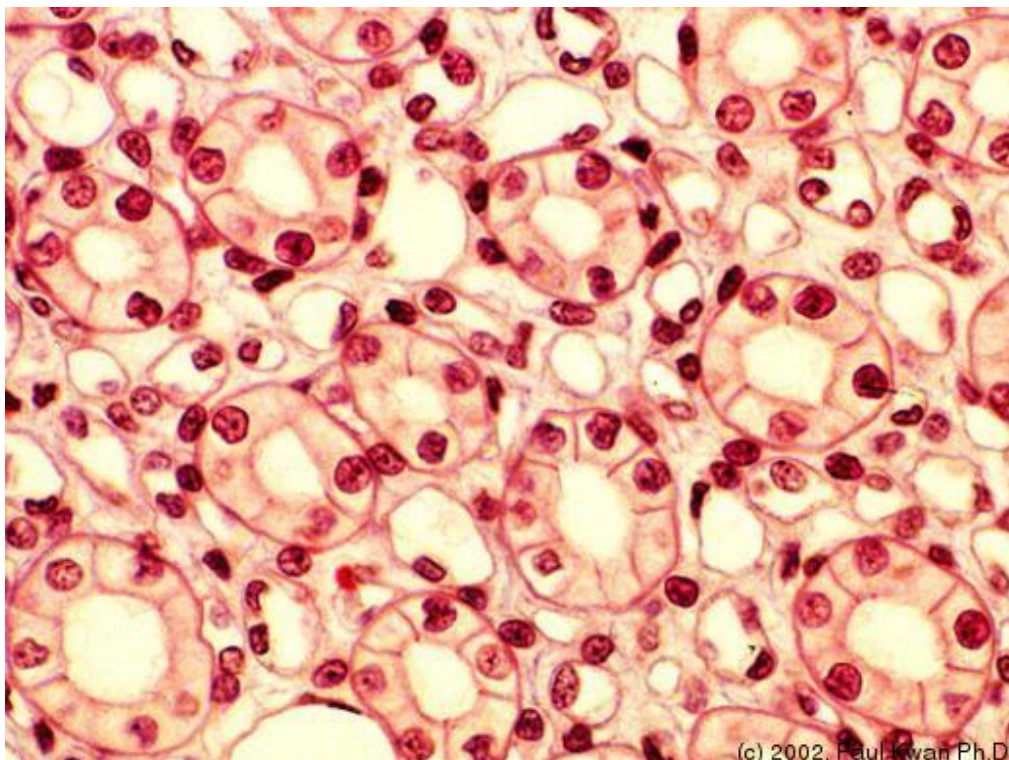

15. Ureter of Horse



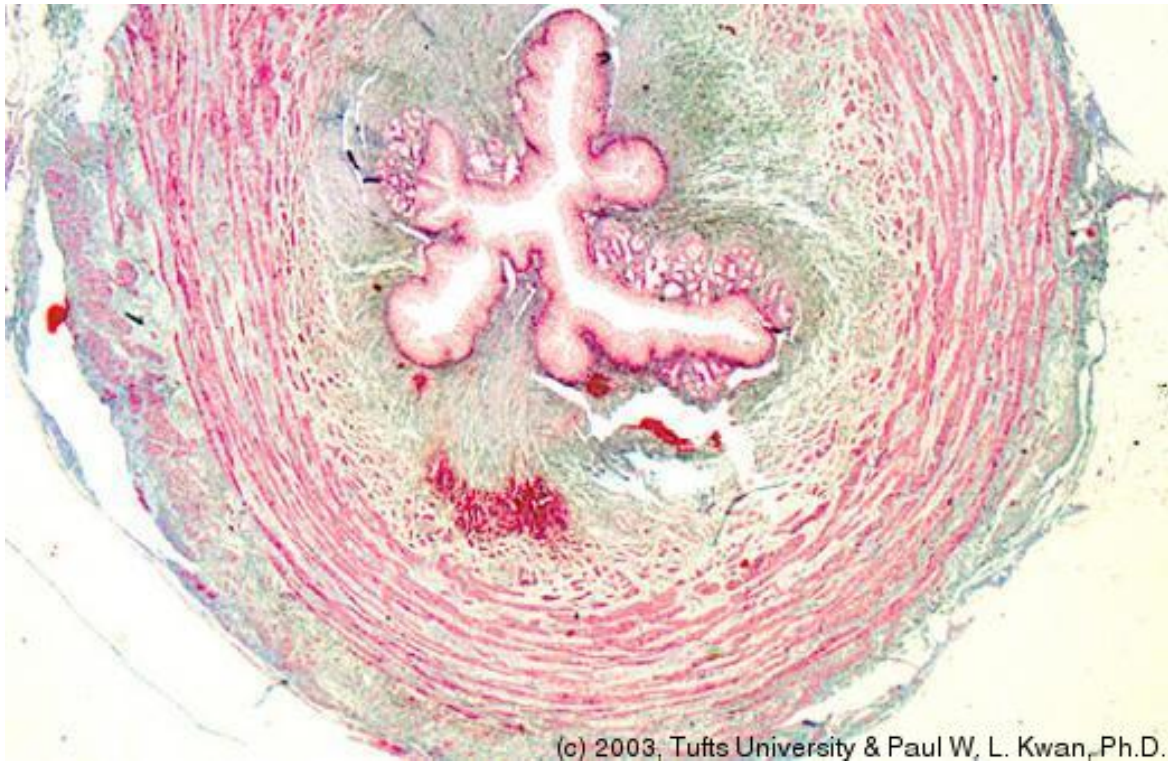

16. Urinary Bladder and Urothelium

