1. Trachea of a Cat



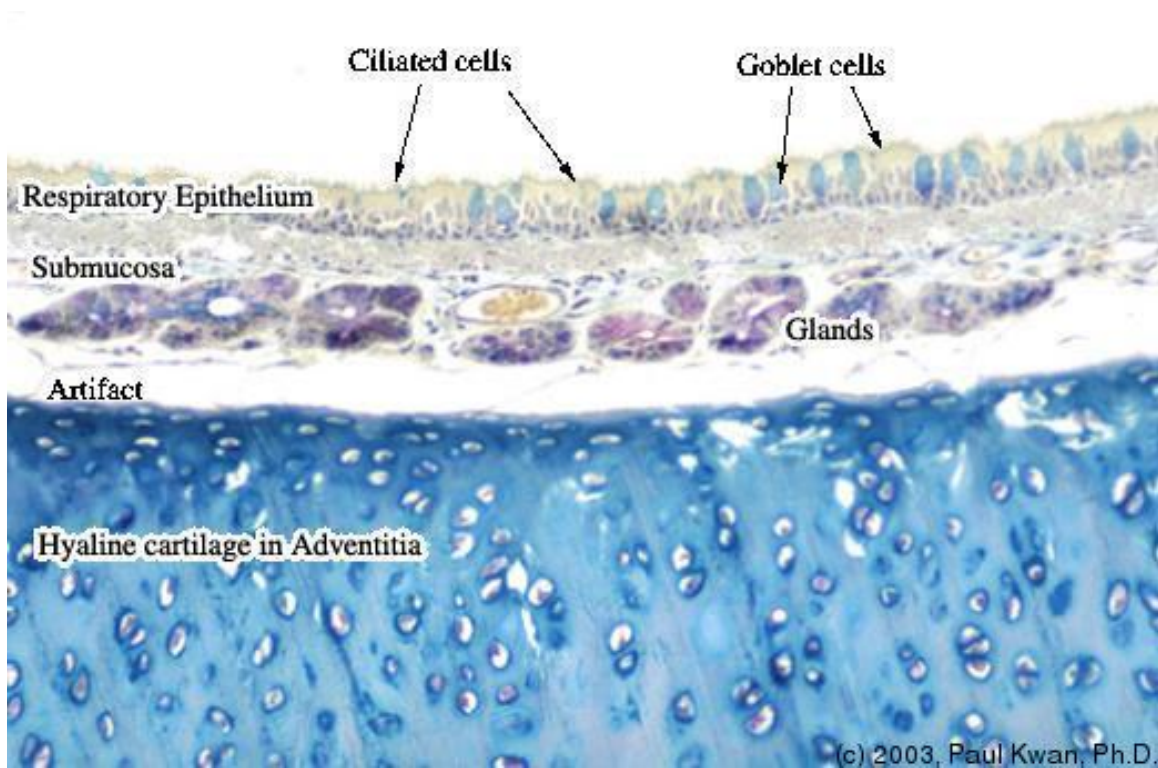

2. Trachea of a Cat at Medium Power



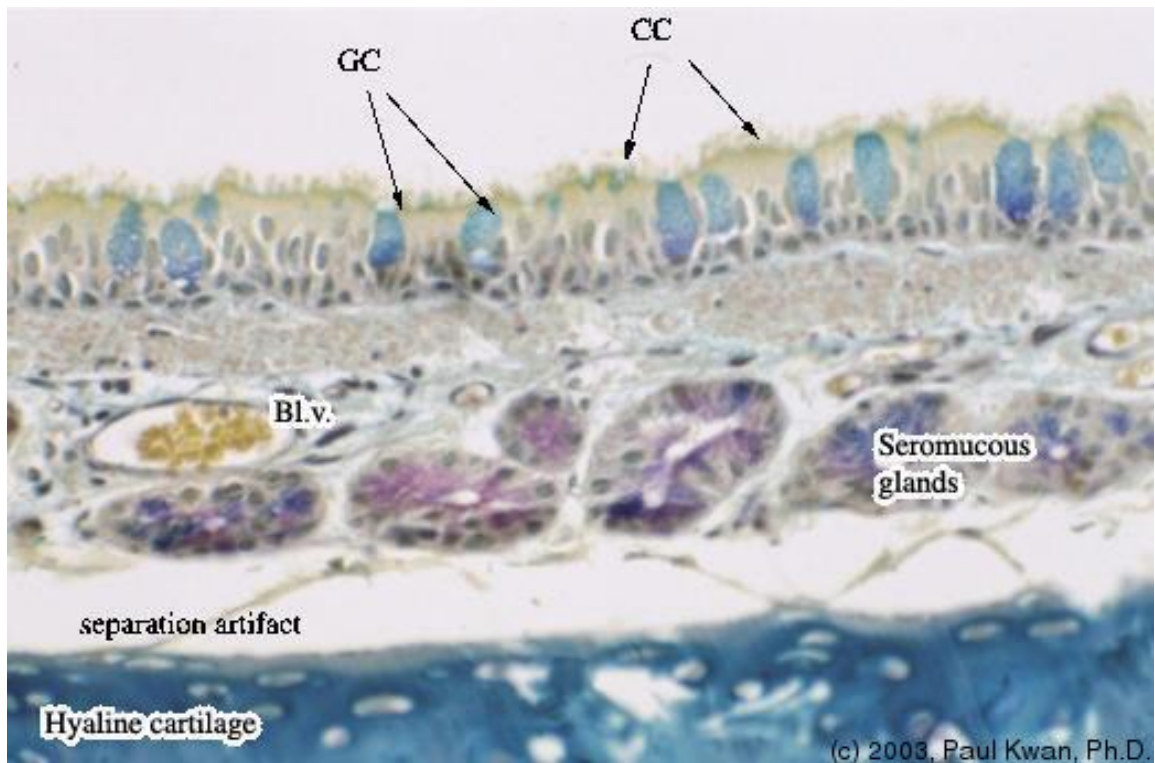

3. Intrapulmonary Bronchus and Pulmonary Artery



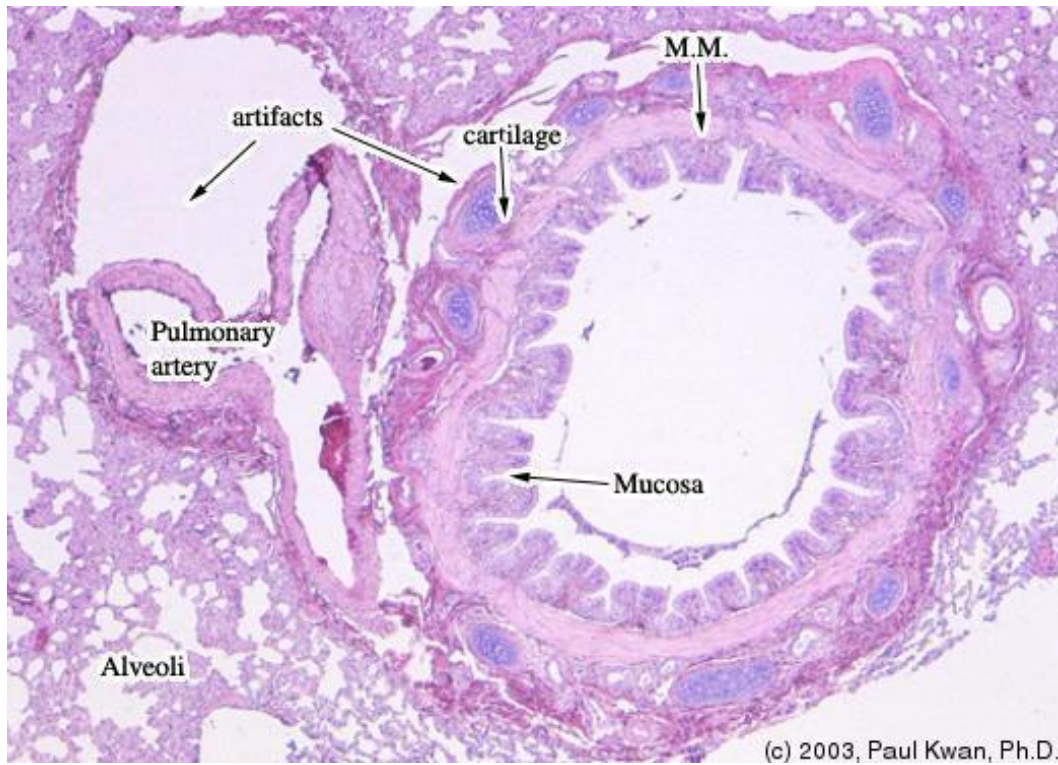

4. Bronchus, Intrapulmonary



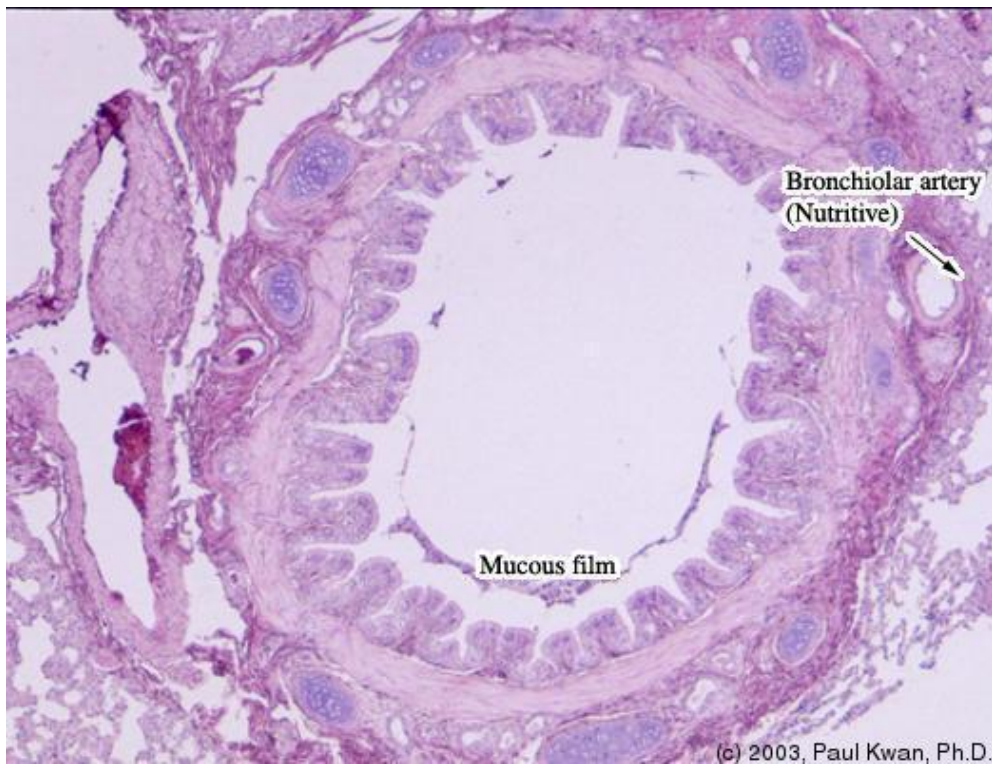

5. Wall of an Intrapulmonary Bronchus



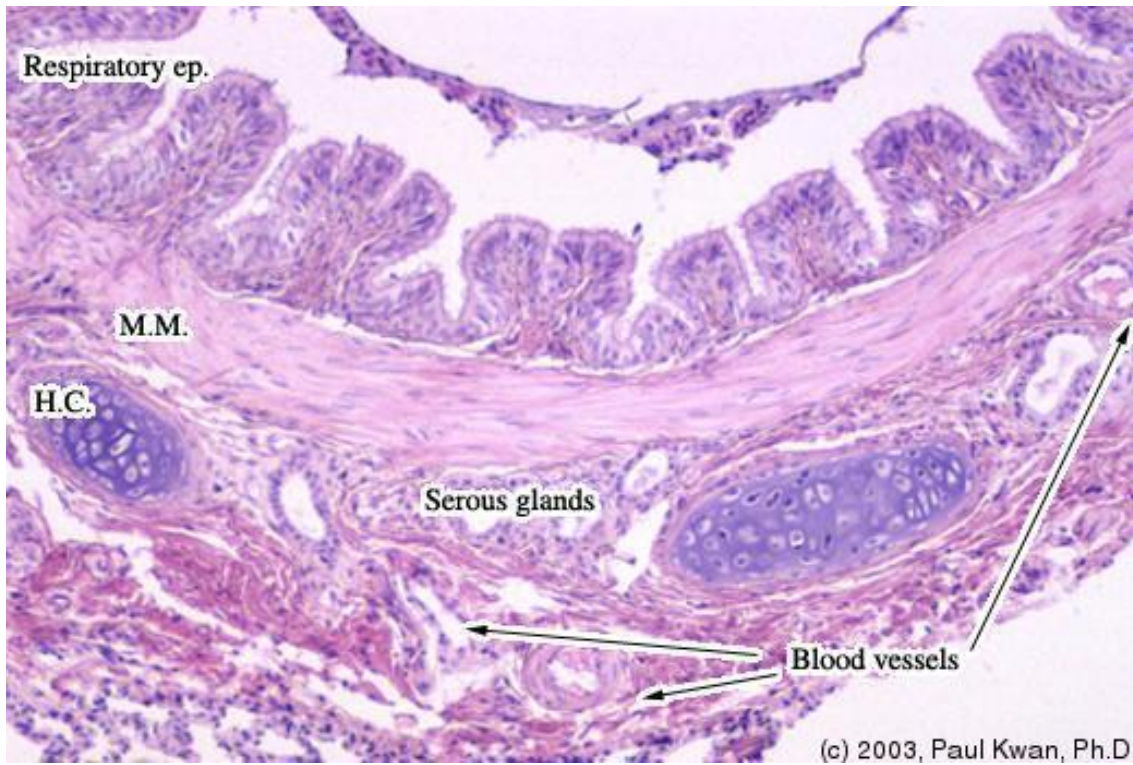

6. Another Section of Intrapulmonary Bronchus



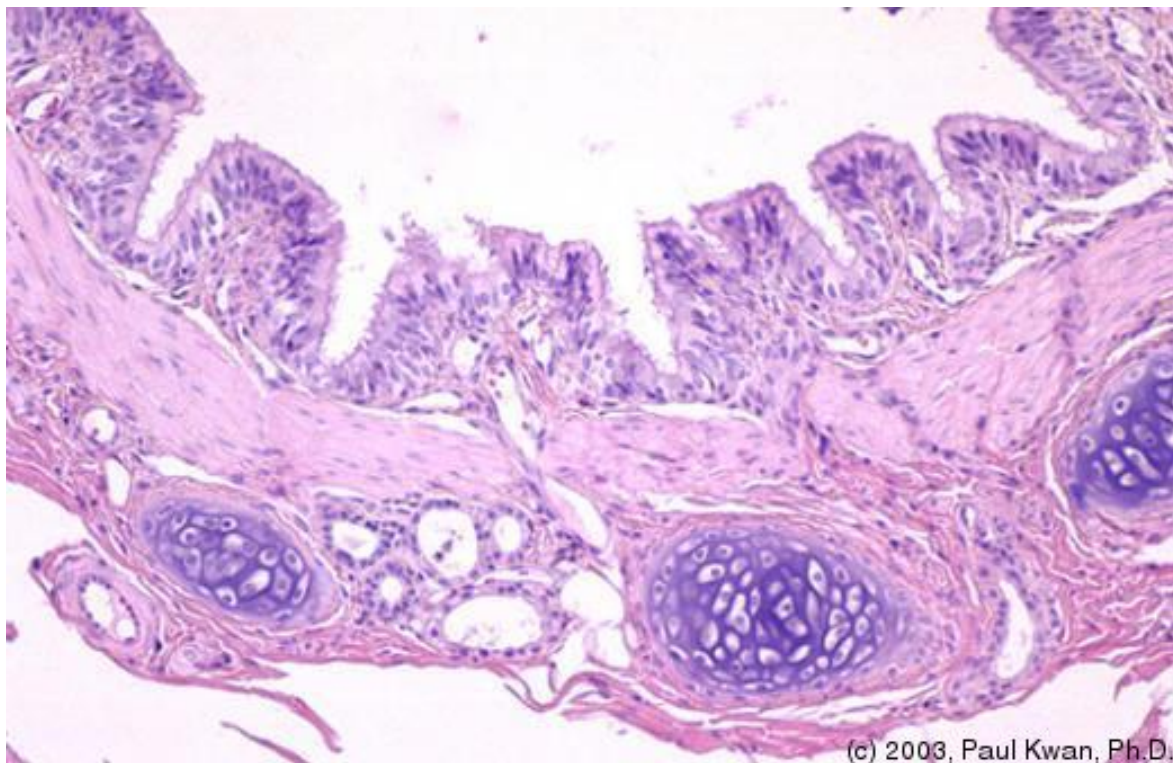

7. Respiratory Epithelium in Intrapulmonary Bronchus



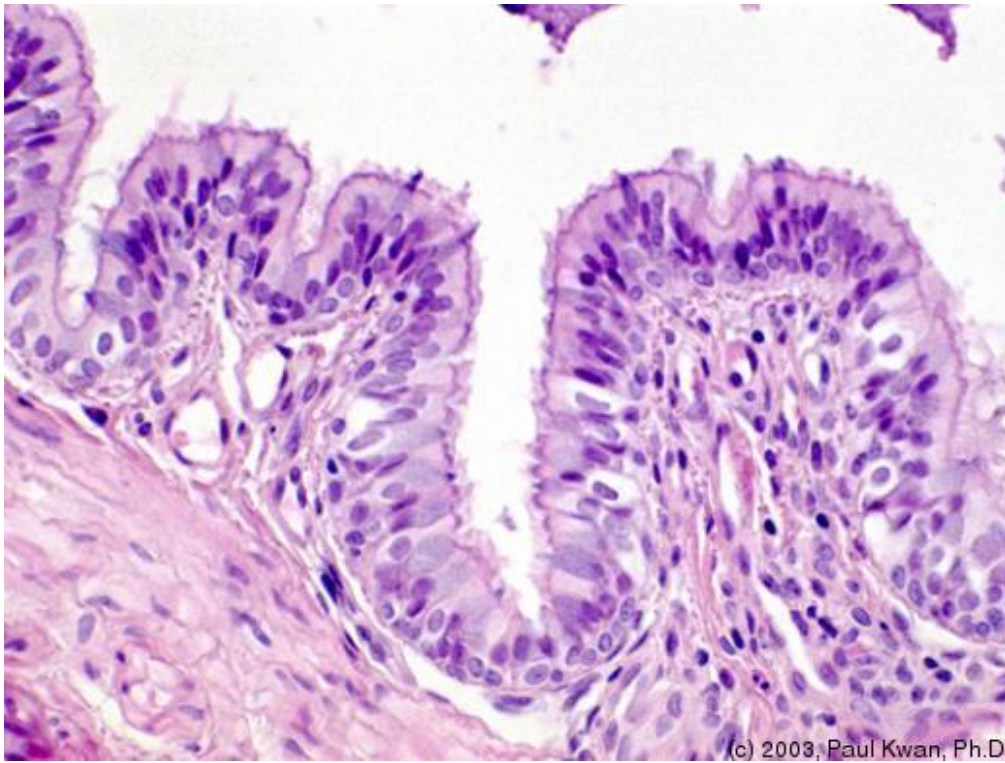

8. Bronchiole, Low Power



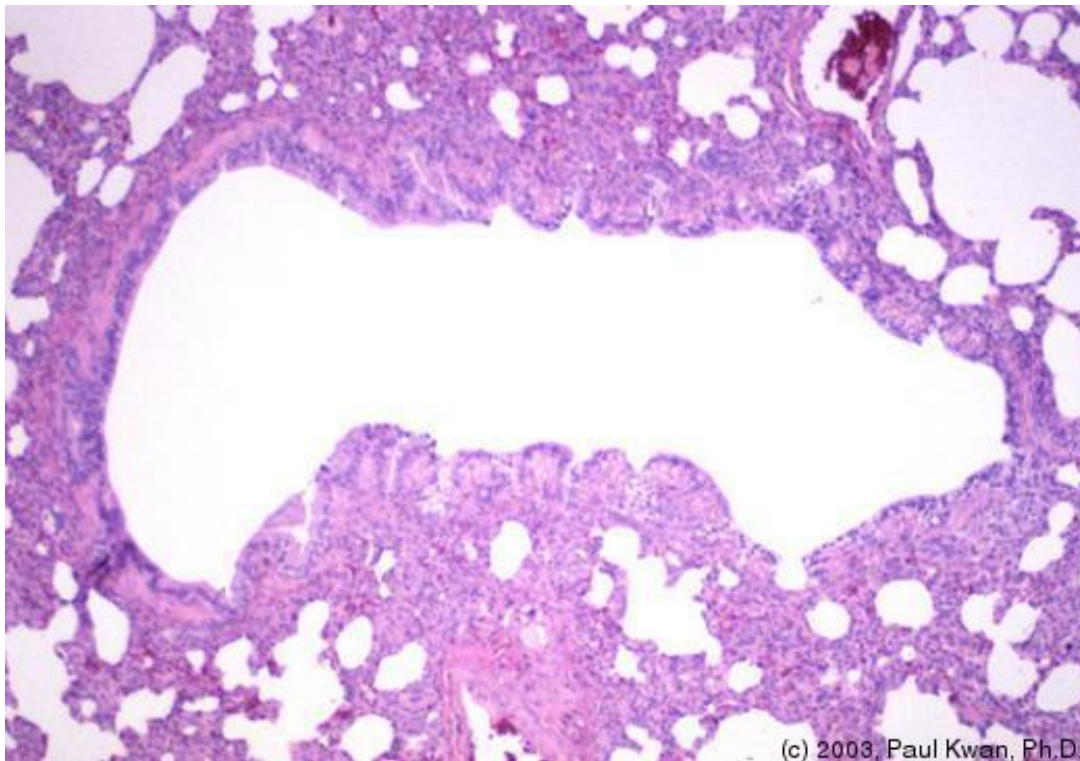

9. Wall of Bronchiole



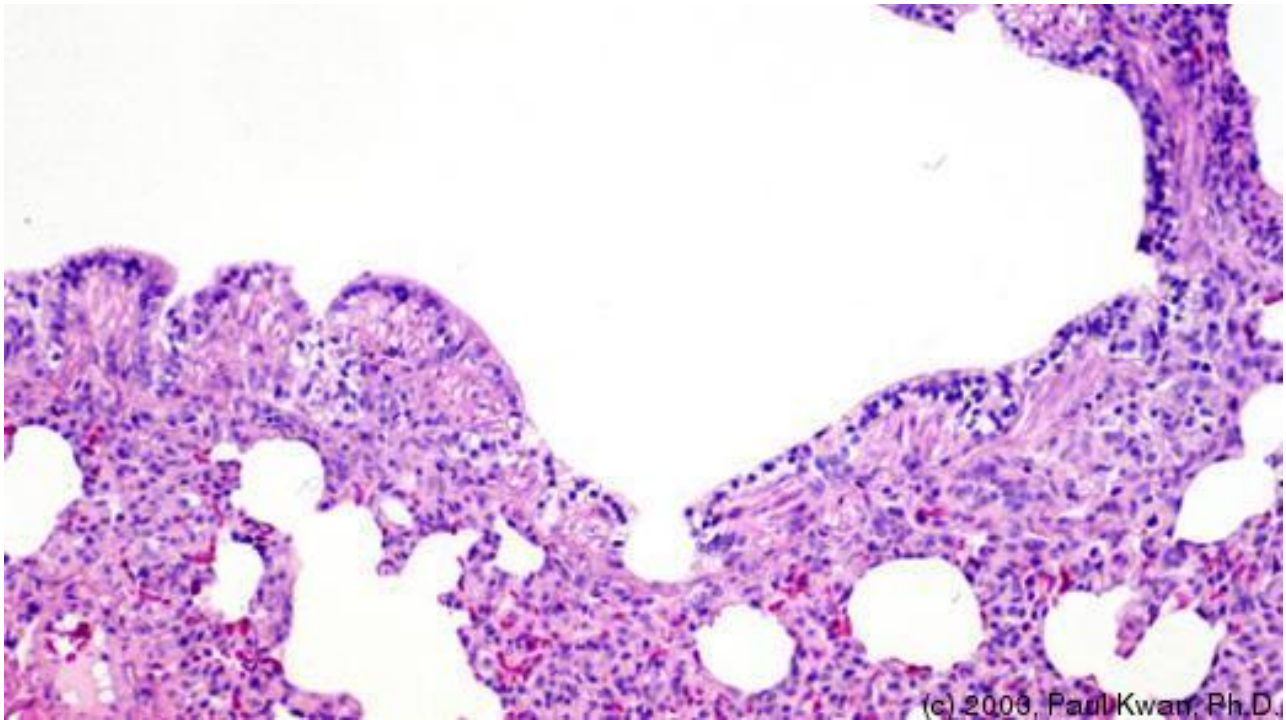

10. Wall of Bronchiole at Higher Magnification



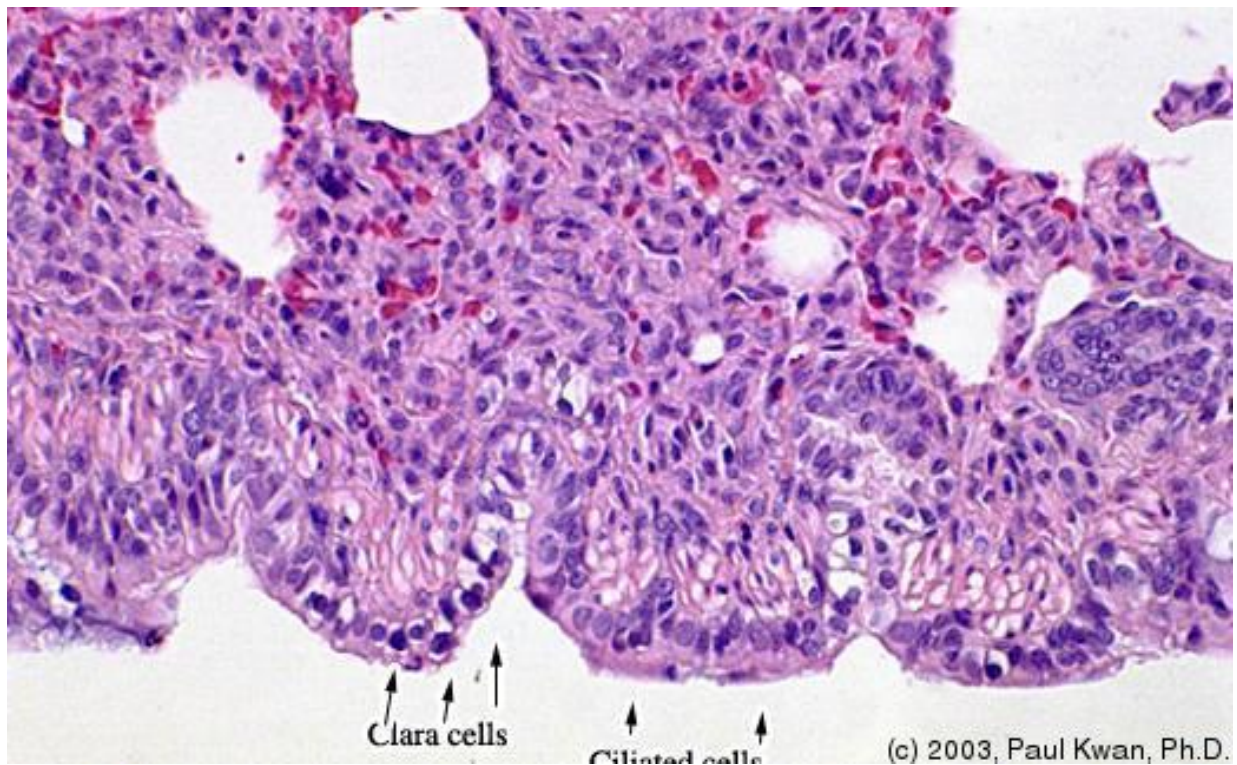

11. Clara Cells in Bronchiole Wall



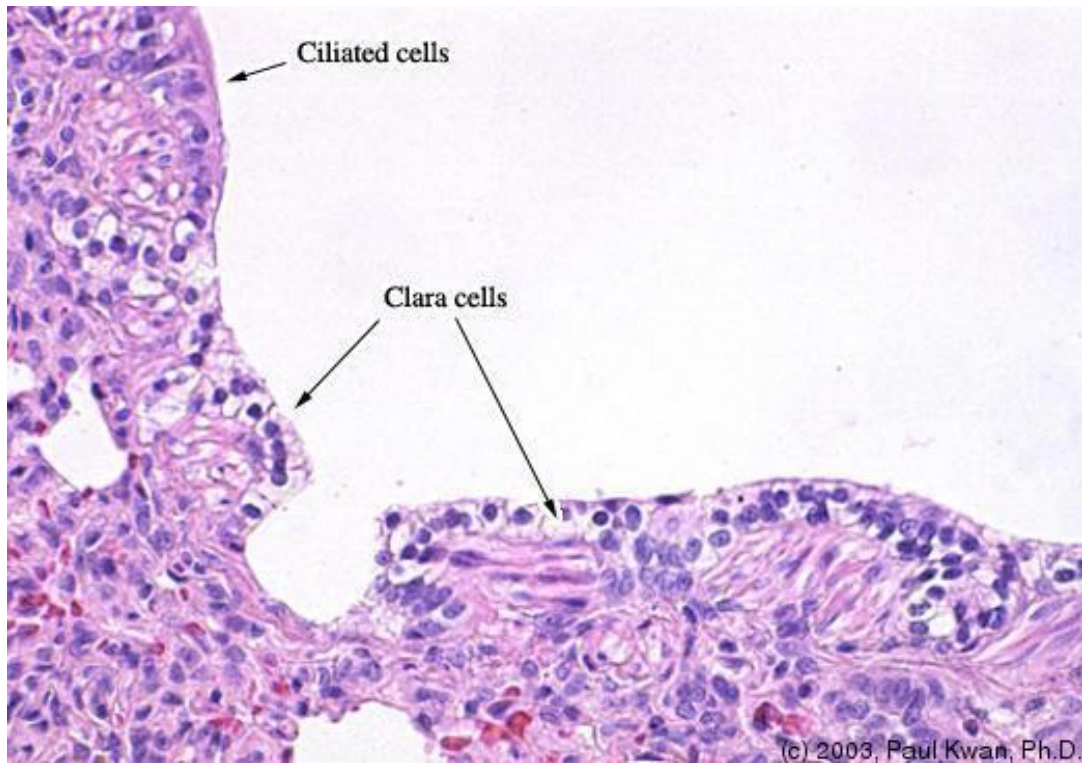

12. Terminal Bronchiole, Respiratory Bronchiole, Alveolar Duct...



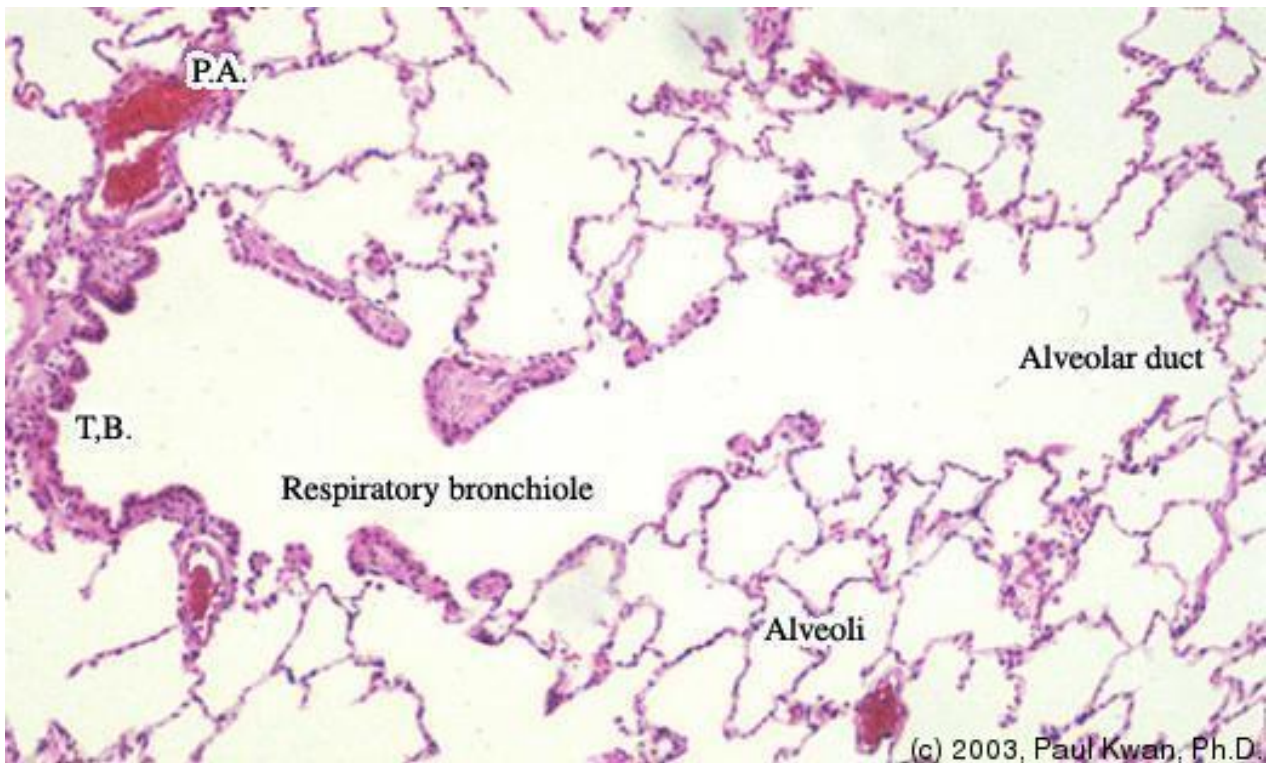

13. Small Pulmonary Vein



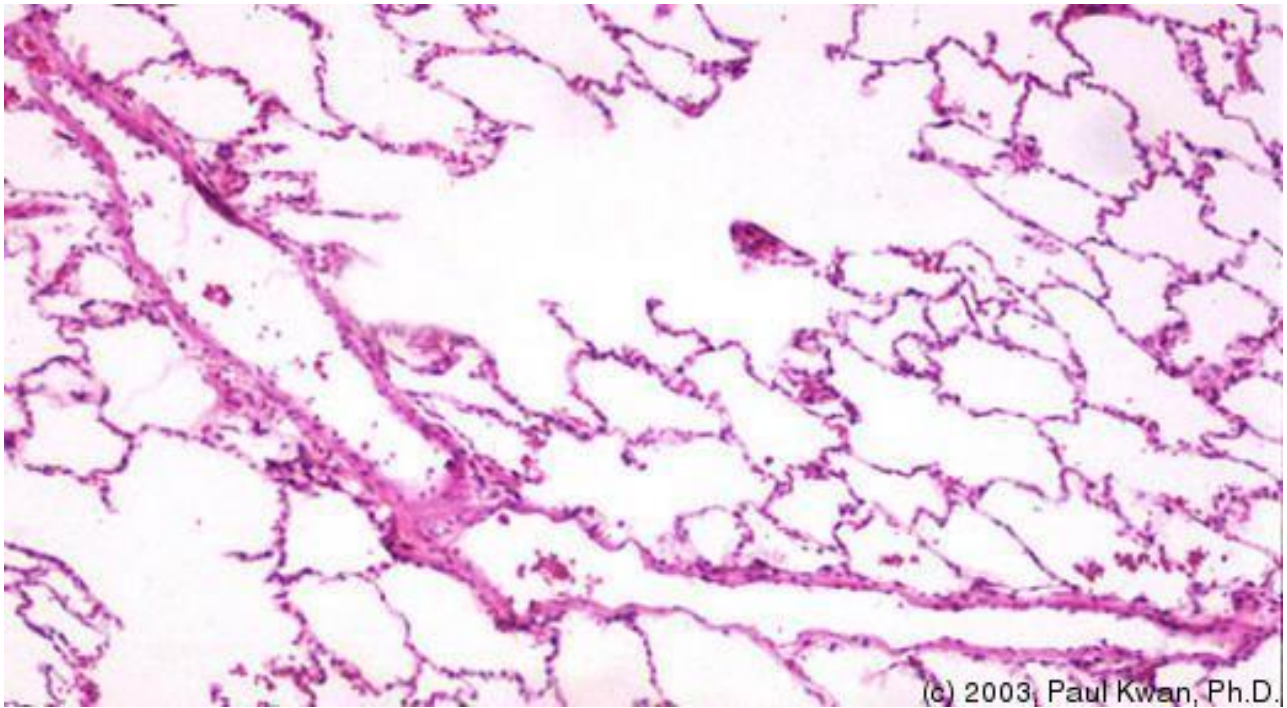

14. Pulmonary Vein, Artery and Bronchus in Calf



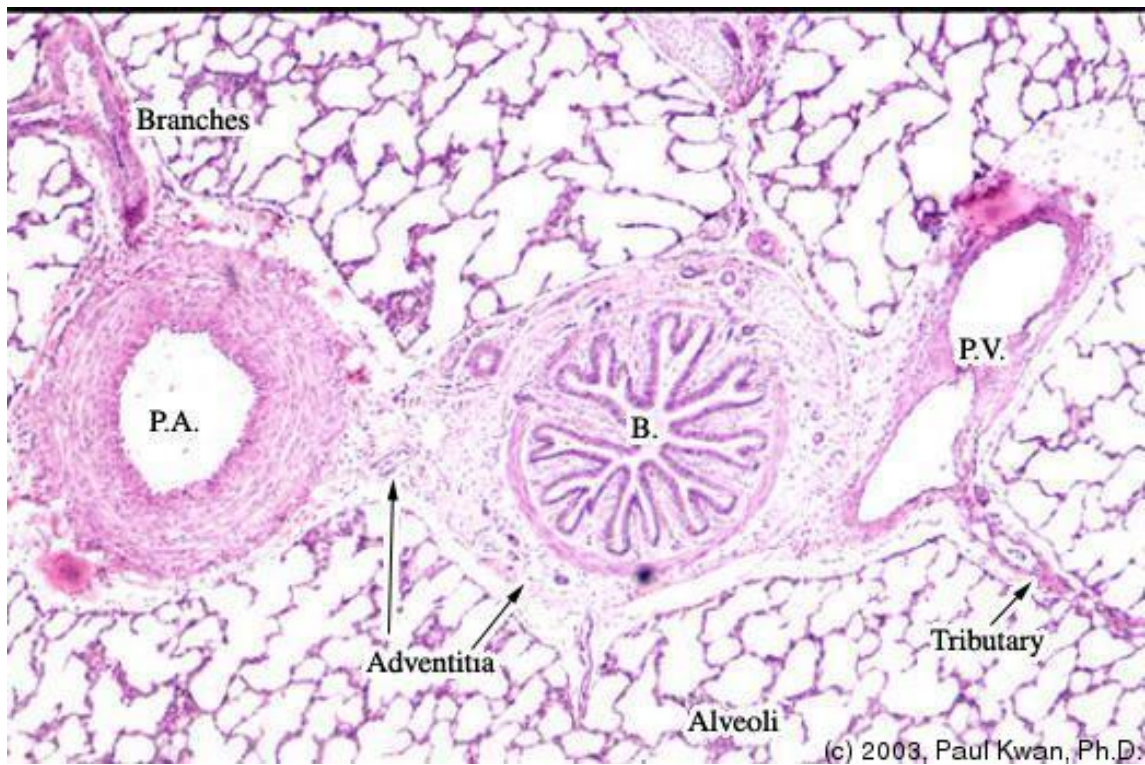

15. Another "Three Ring Circus" in the Bovine Lung

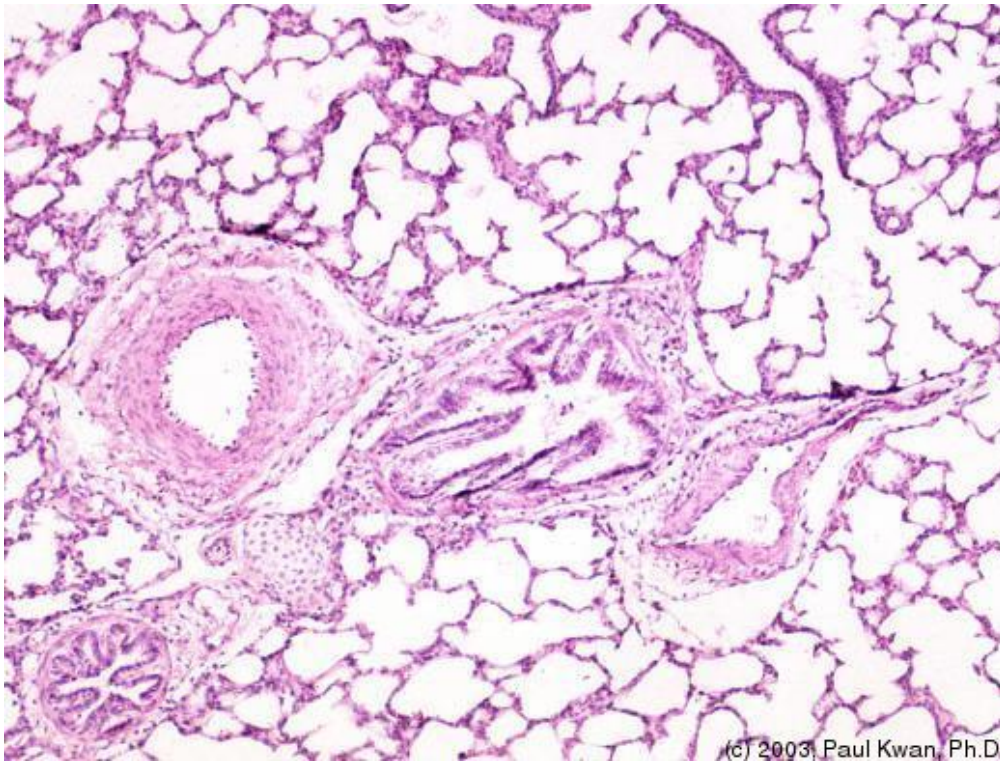

16. Bronchial Artery



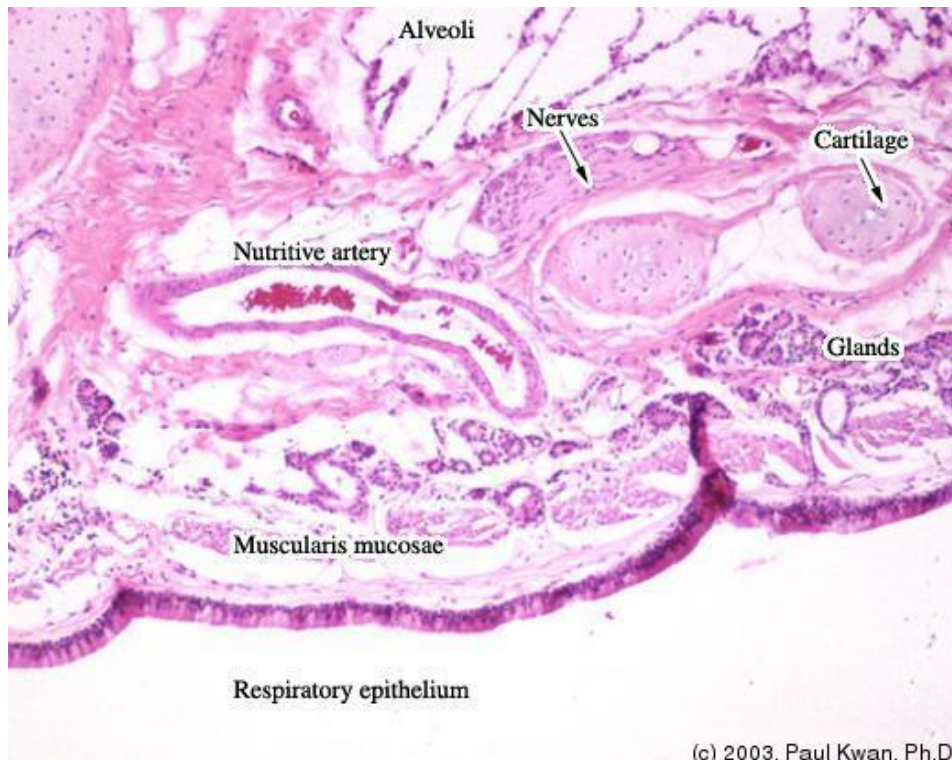

17.

Visceral Pleura

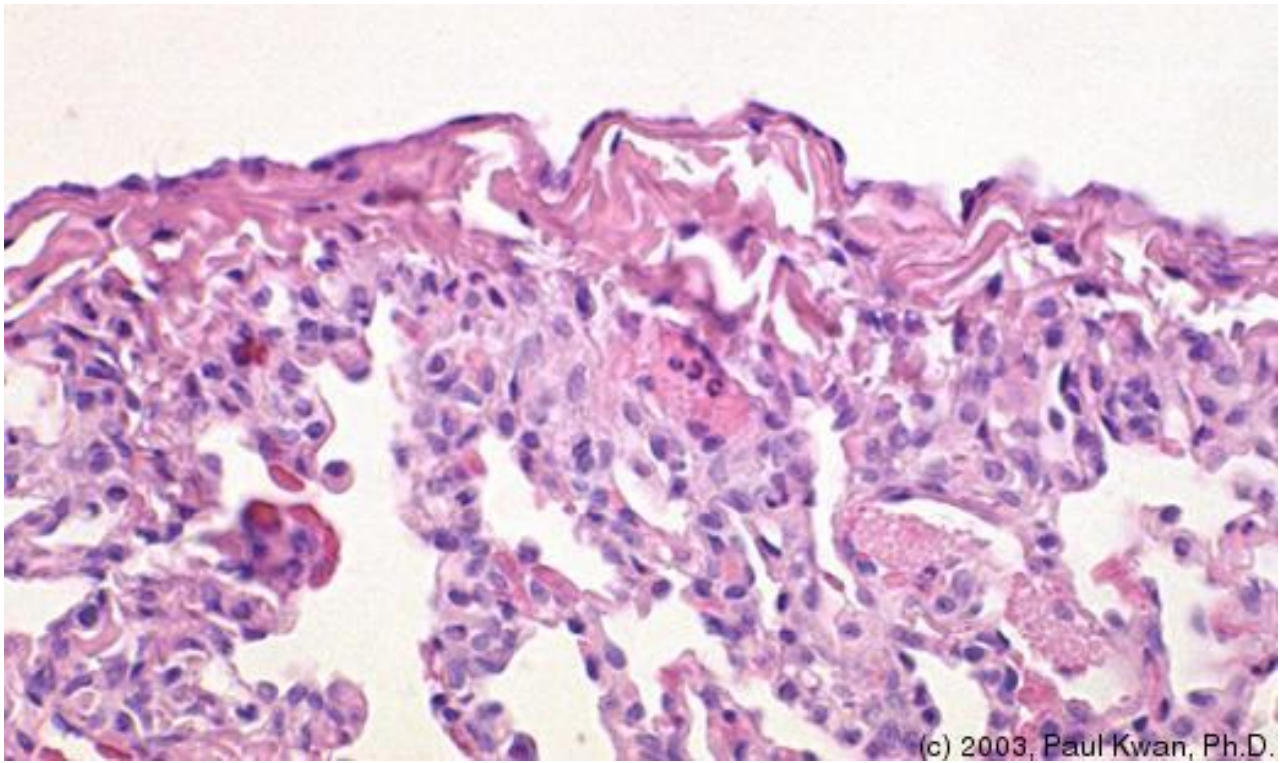

18.

B.A.L.T. Bronchus Associated Lymphoid Tissue



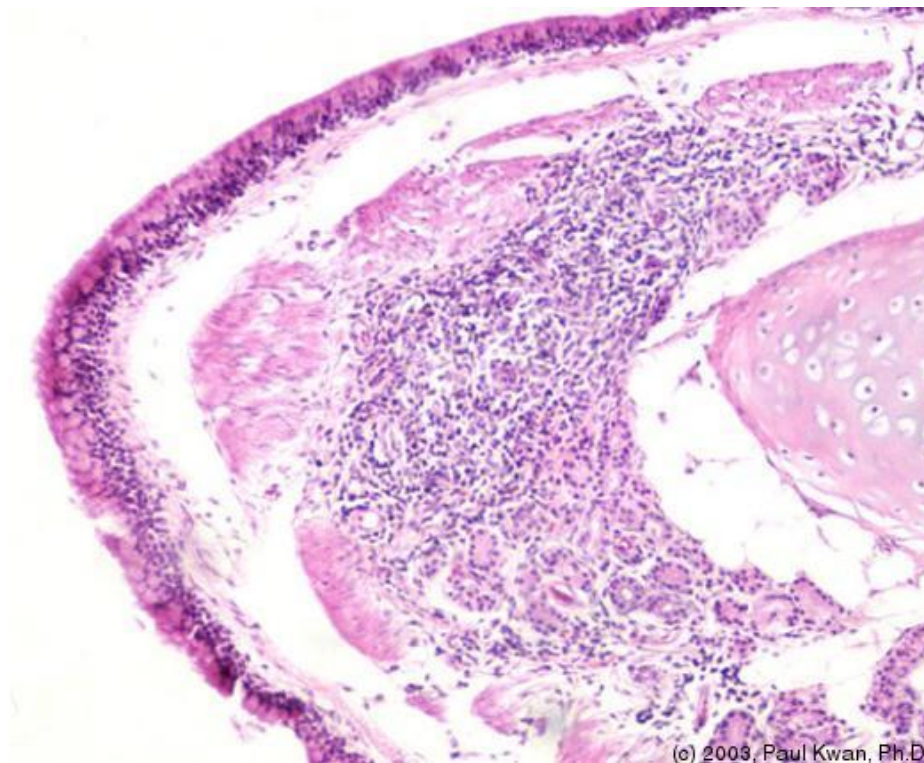

19. Sectioning Artifact, Respiratory Epithelium



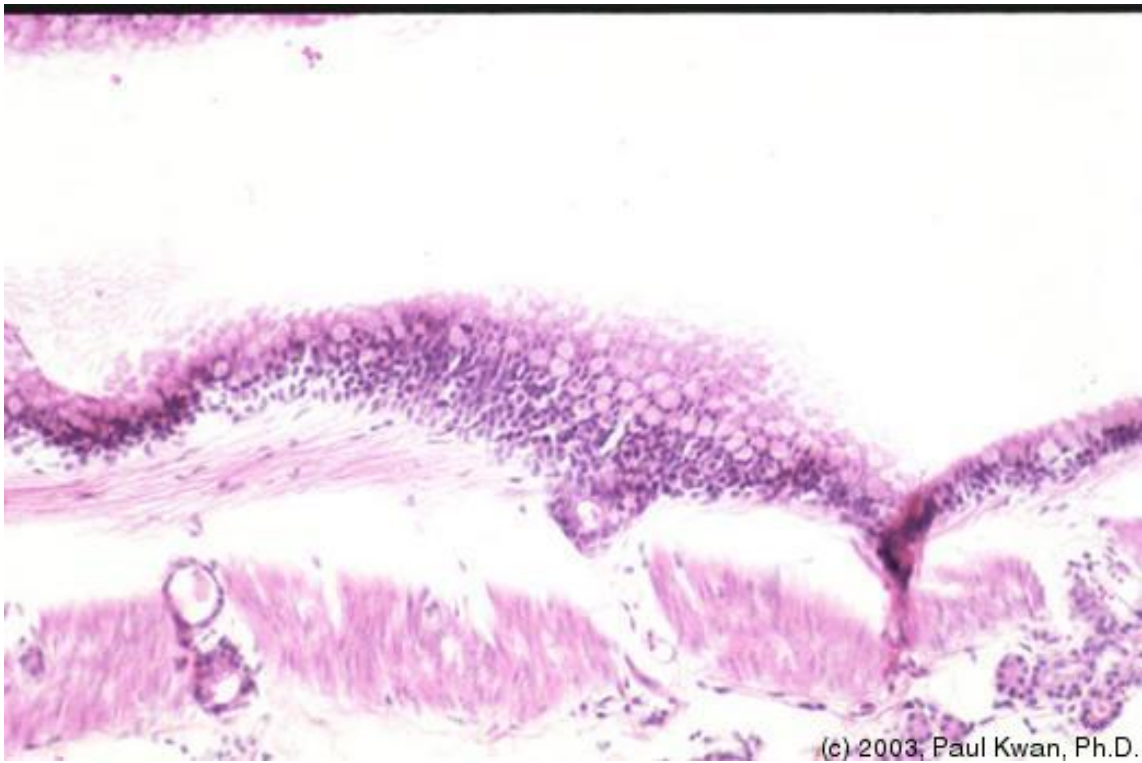

20. Another Sectioning Artifact

