1. Skin of horse with simple hair follicles



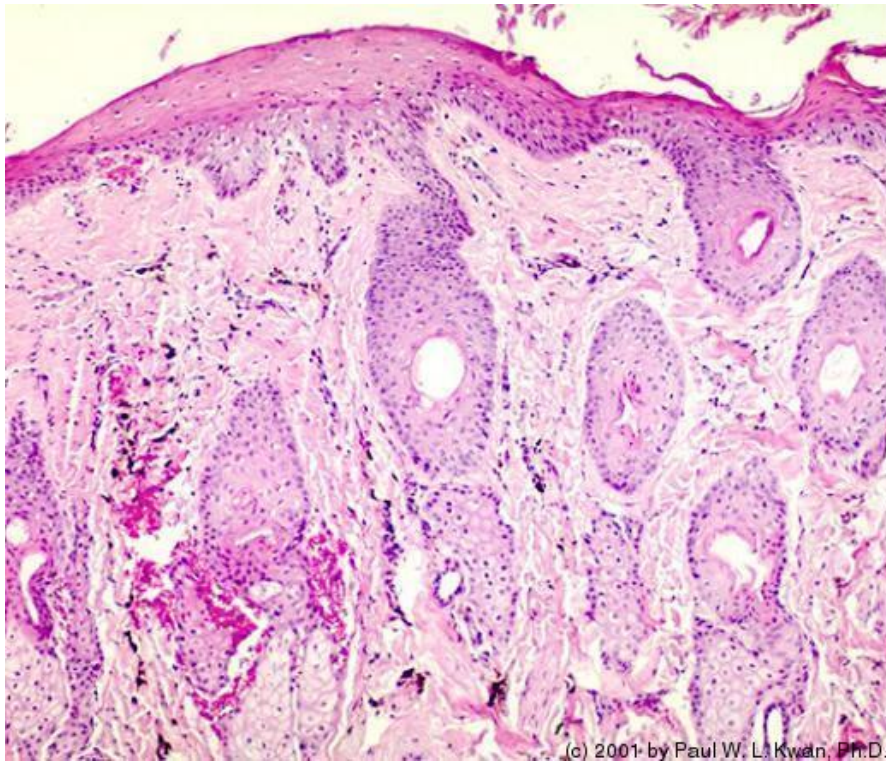

2. Stratified squamous keratinized epithelium and hair follicle...



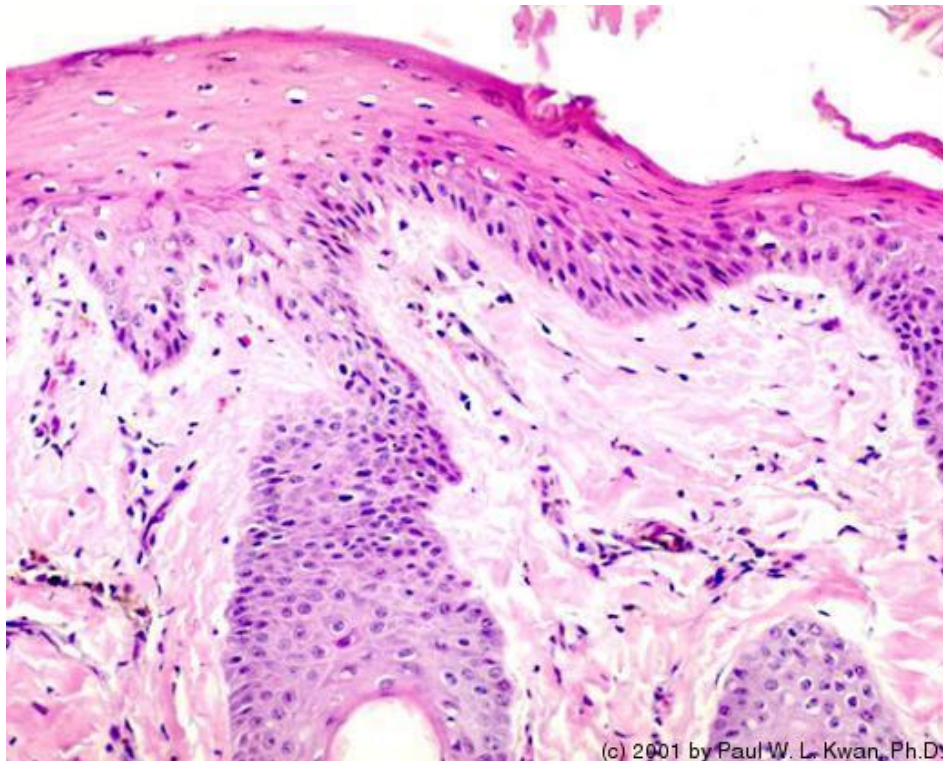

3. Skin of horse with sebaceous glands and hair follicles



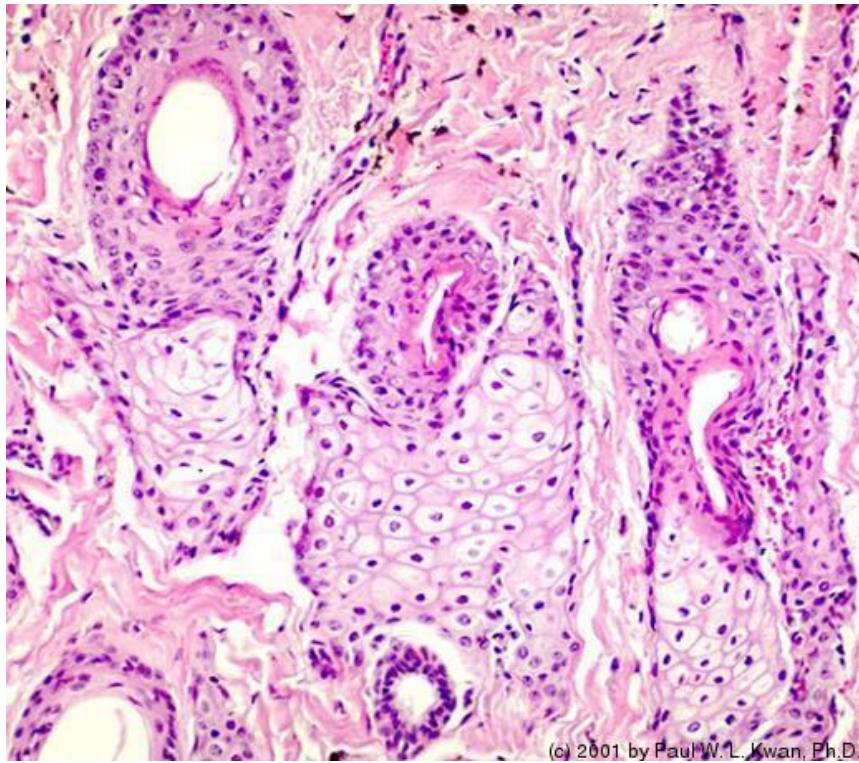

4. Epidermis of horse



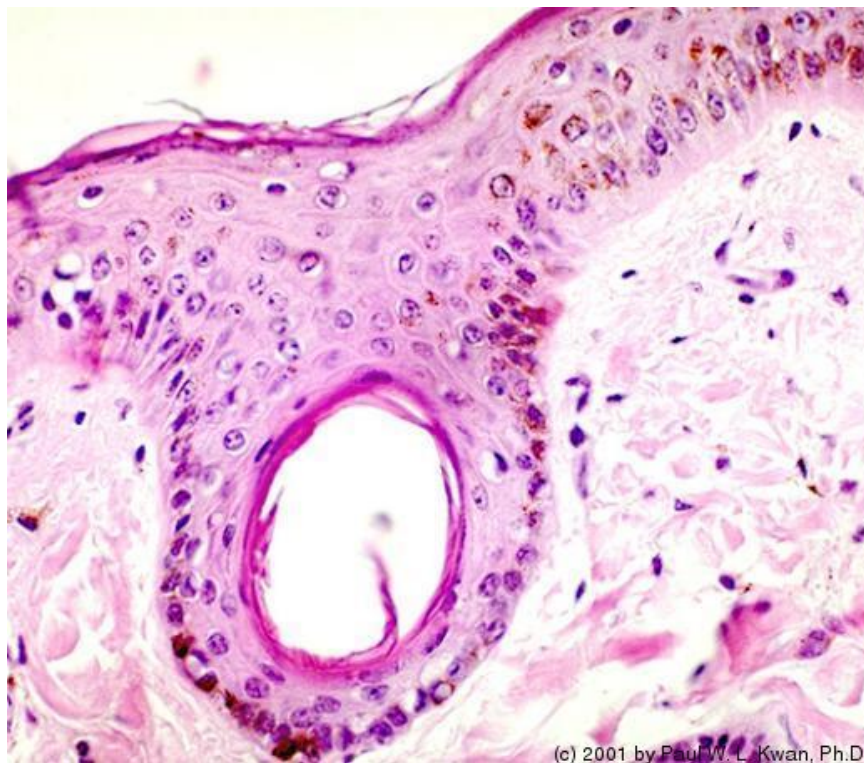

5. Sebaceous glands in the skin of horse



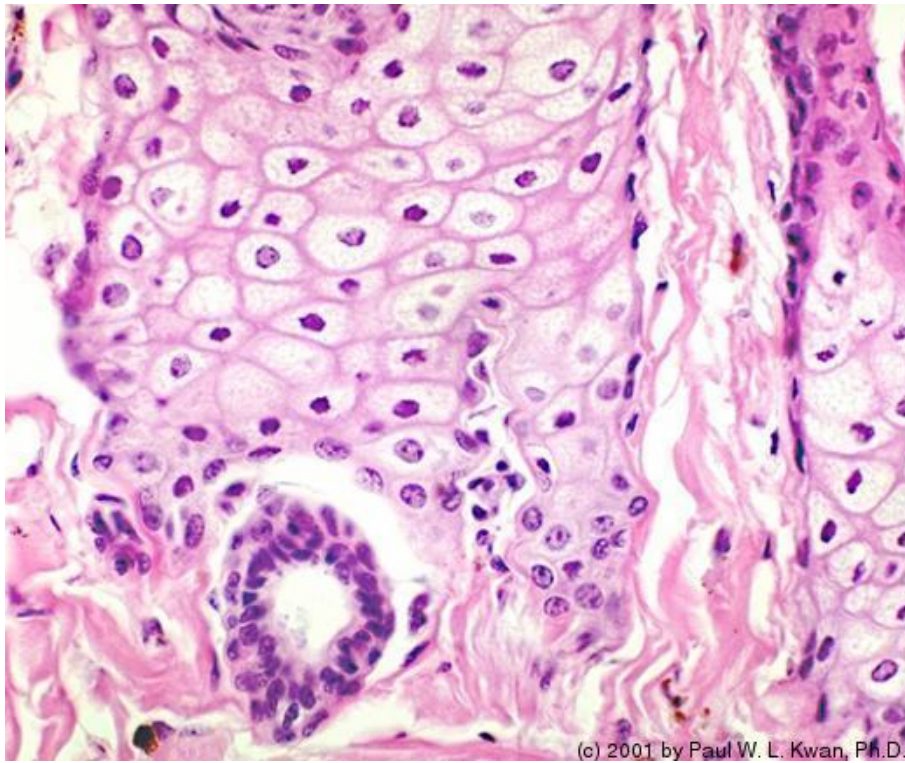

6. Skin of horse with melanoma



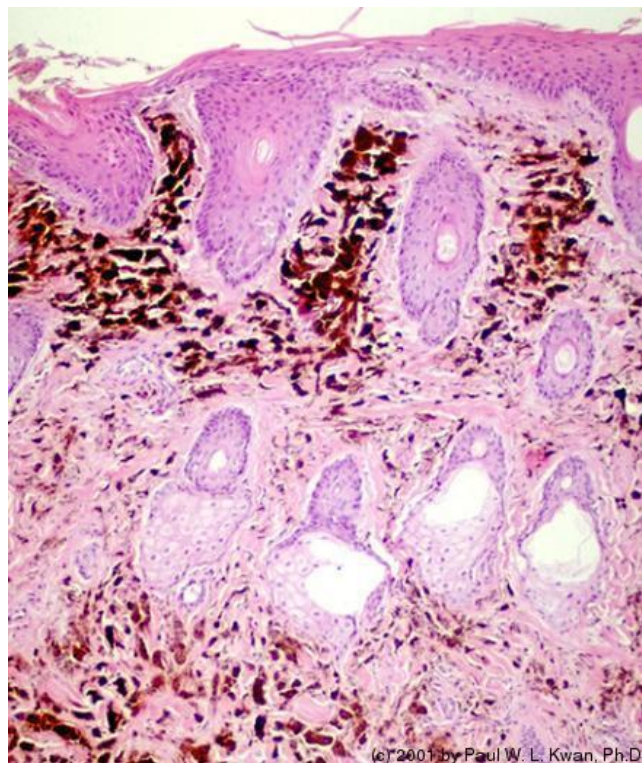

7. Lymph node of horse with melanoma.



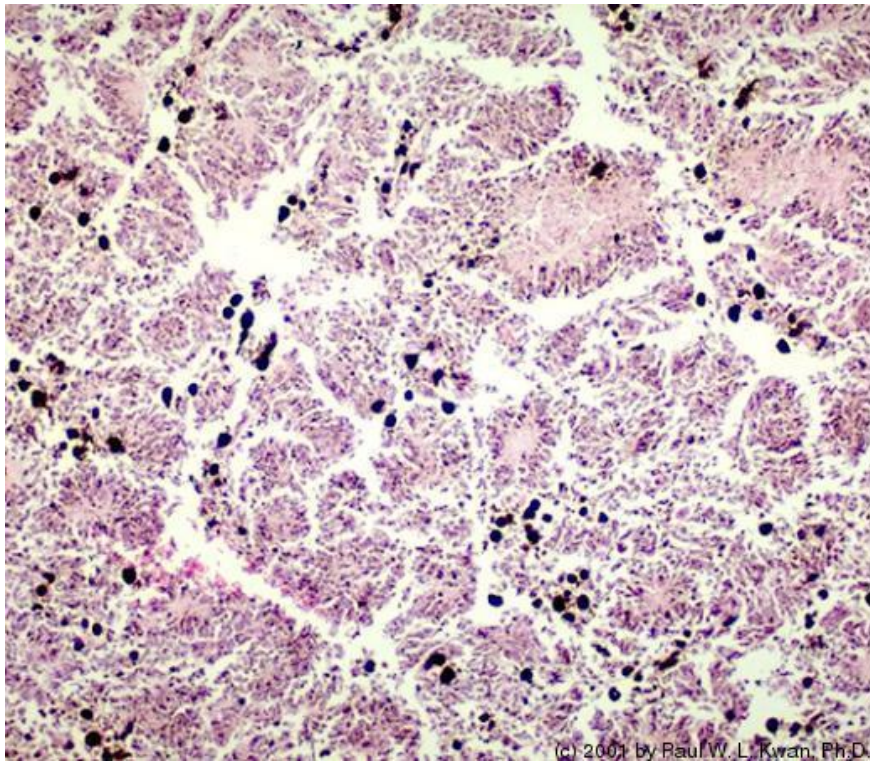

8. Canine sebaceous glands.



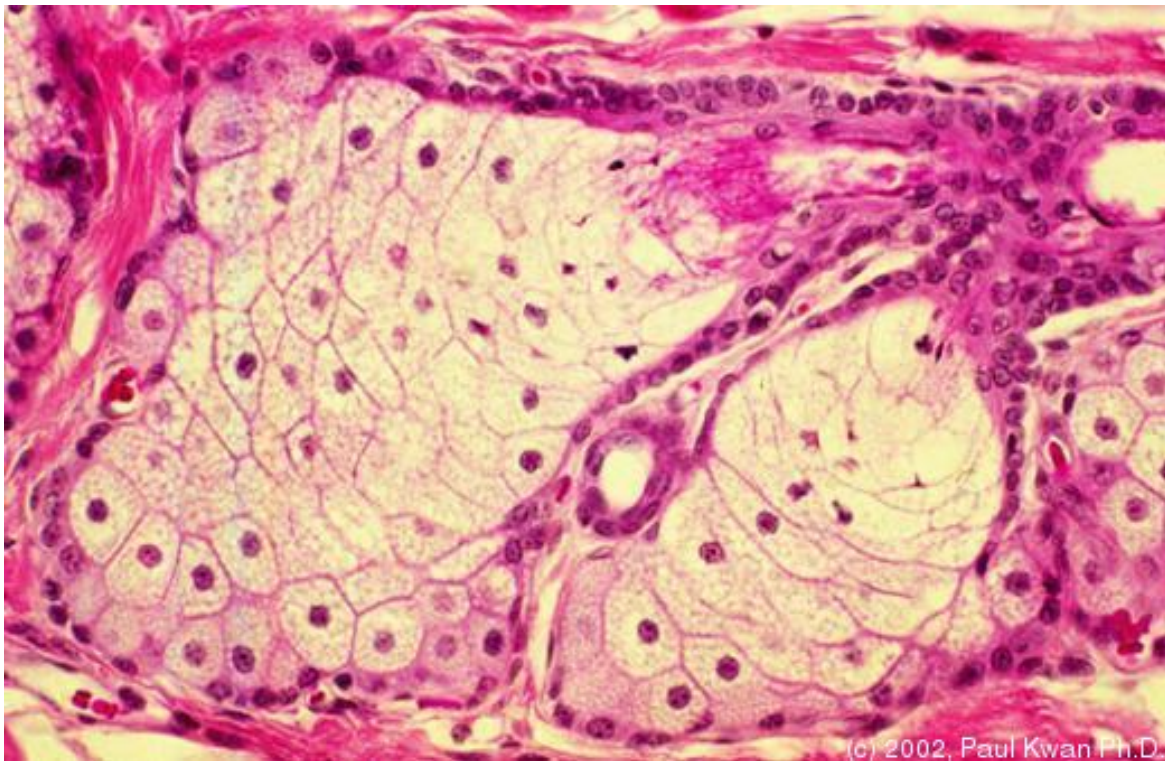

9. Aprocrine sweat glands in a dog.



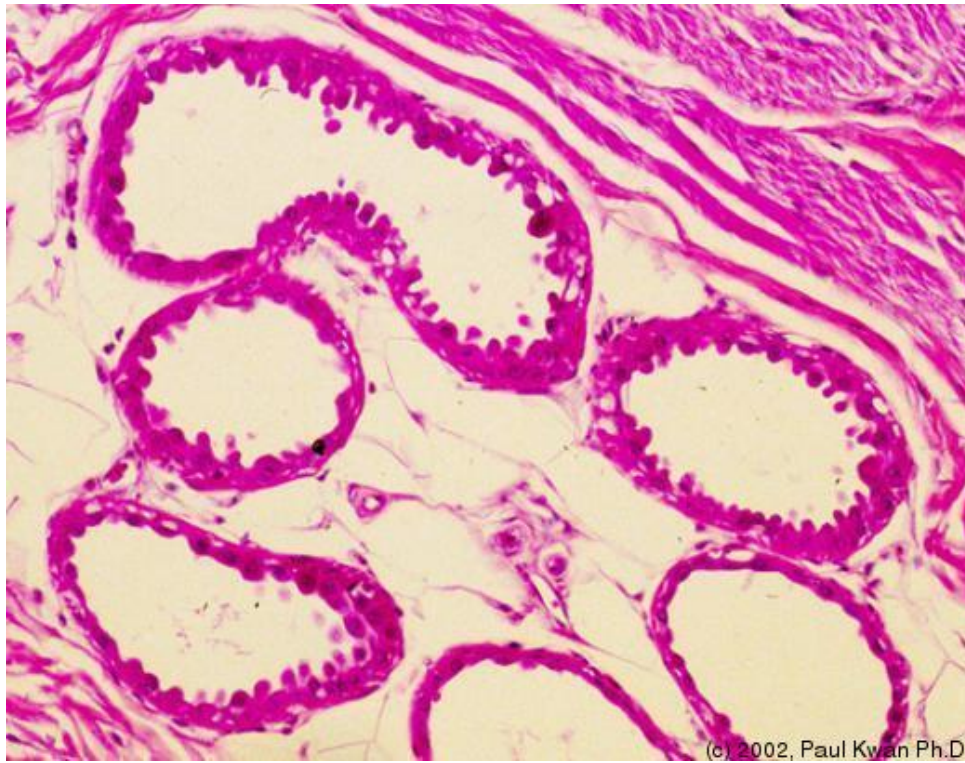

10. Compound hair follicle in dog.



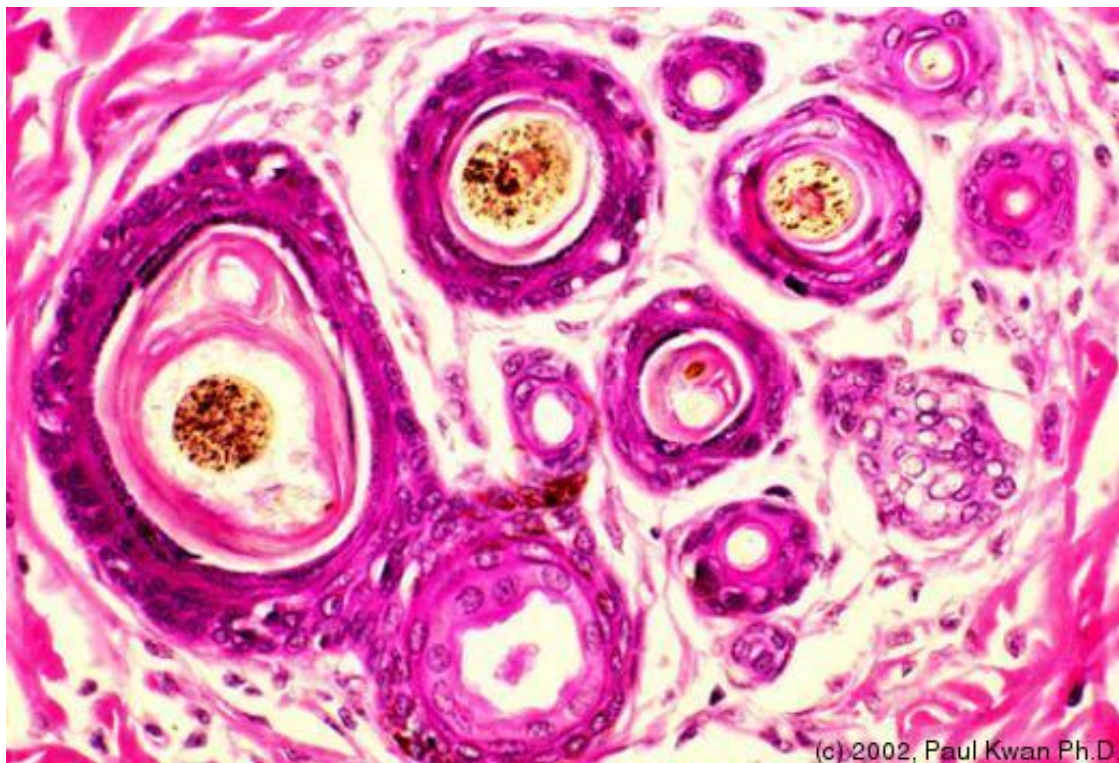

11. Thick skin from a dog.



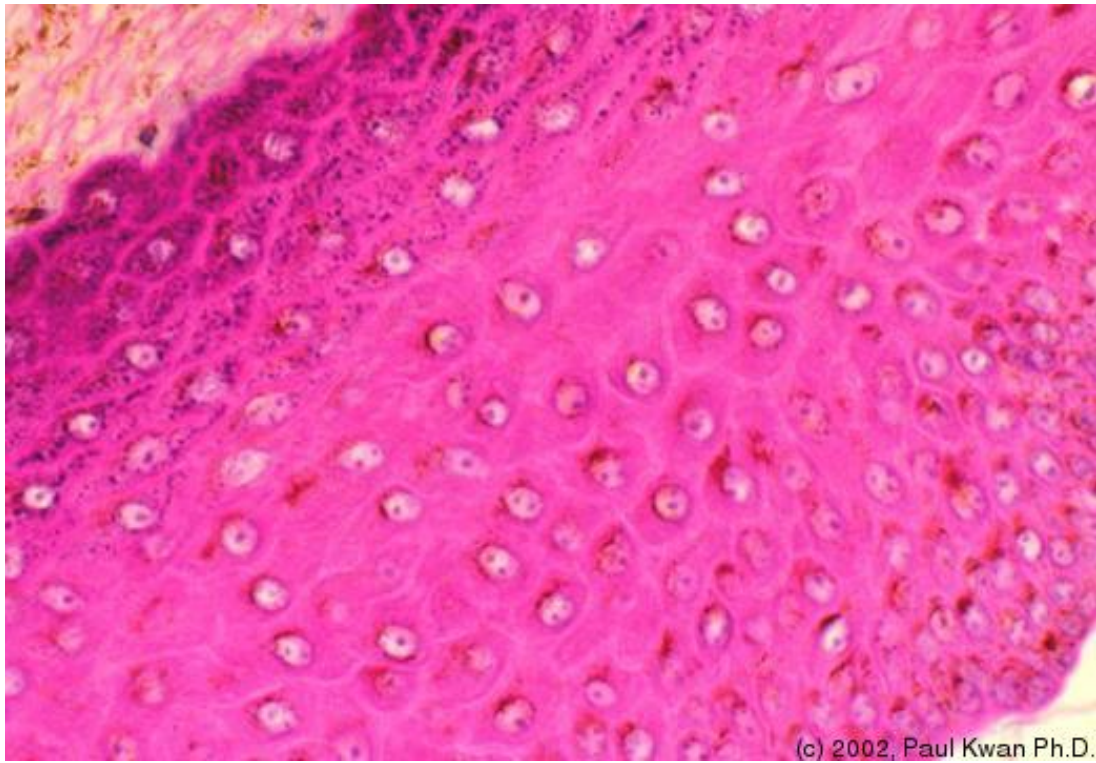

12. Digital pad of the dog, higher mag.



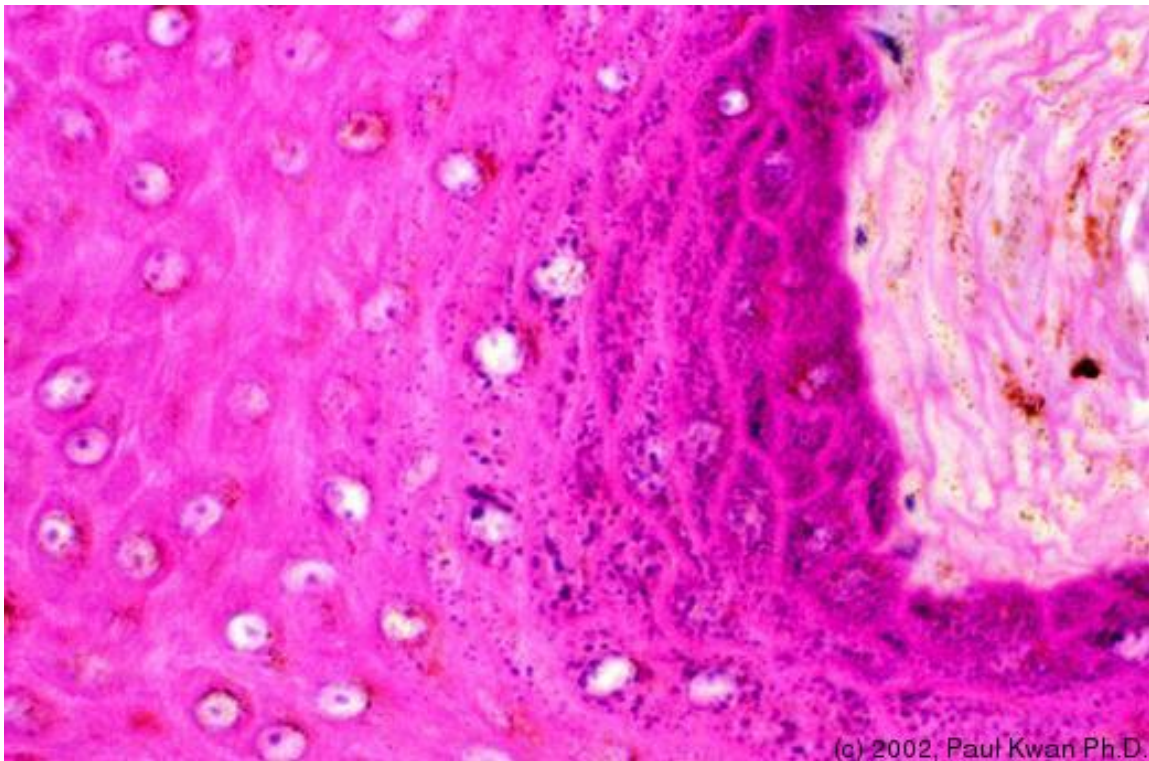

13. Digital pad of the dog.



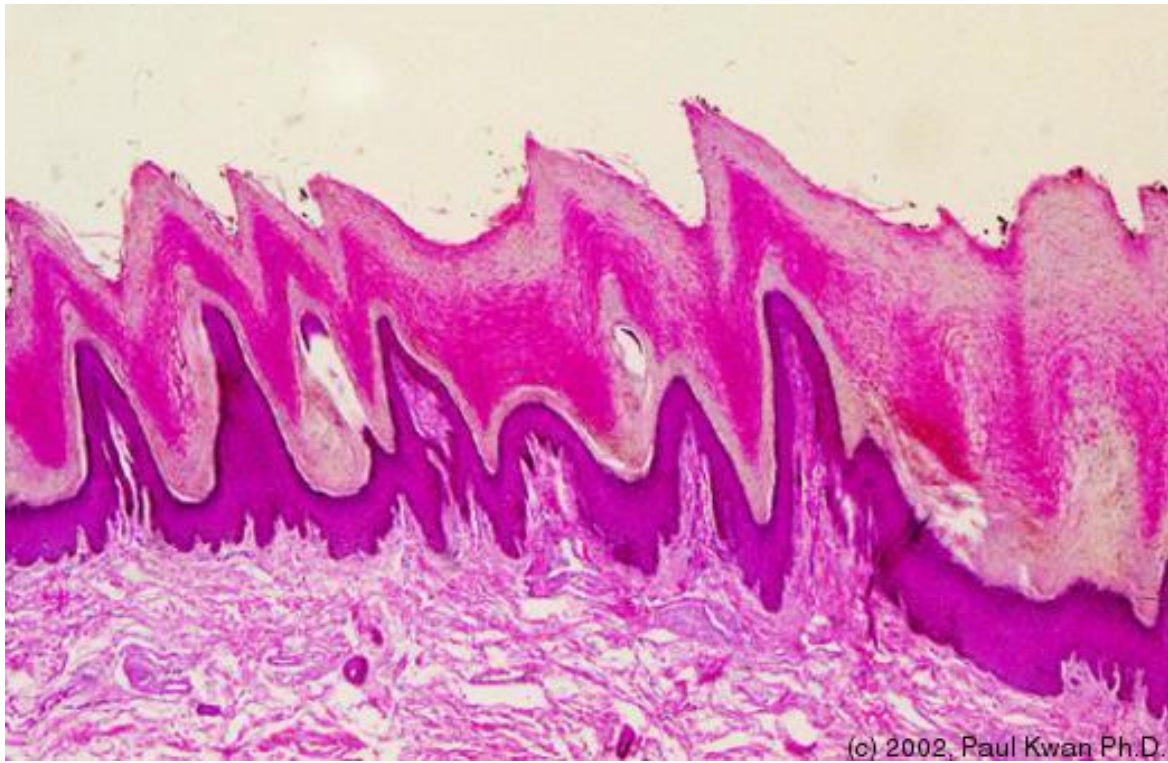

14. Sinus hair follicle from a dog.

