1. Fibrinous Pleural Effusion

Fibrinous Pleural Effusion



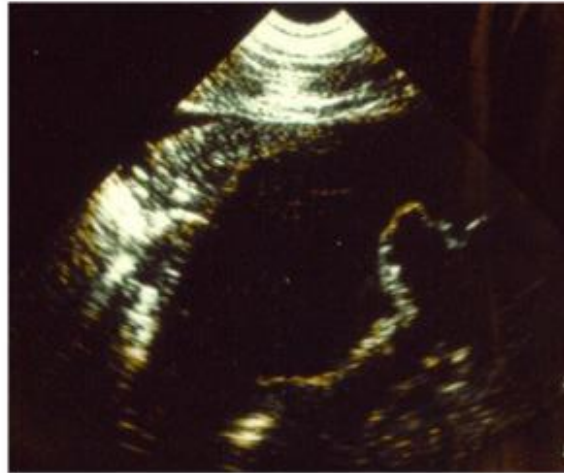

(c) 2003, Angeline Warner, D.V.M., D.Sc.

2. Mesothelioma

Mesothelioma



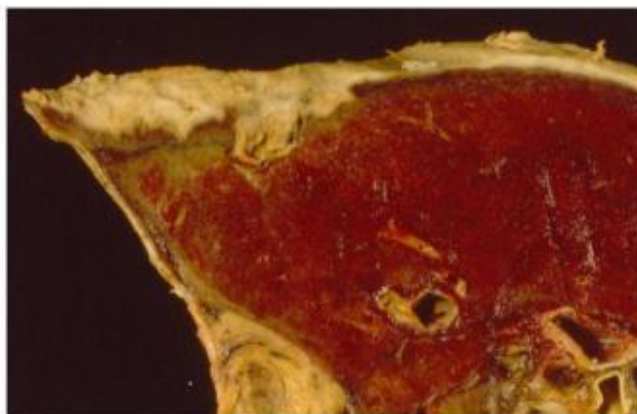

(c) 2003, Angeline Warner, D.V.M., D.Sc.

3. Thoracocentesis

Thoracocentesis



(c) 2003, Angeline Warner, D.V.M., D.Sc.

4. Pleural Fluid Analysis

Pleural Fluid Analysis

- Volume: 10L (1 side)
- Total Protein: 5.9 g/dl
- Nucleated cells: 98,000/ul (89%PMN, 9% lymphocytes, 2% macrophages)
- Gram Stain: PMN and Macrophages contain intracellular gram positive cocci
- Culture: *Streptococcus*

(c) 2003, Angeline Warner, D.V.M., D.Sc.

5.

Pleural Fluid Cytology

Pleural Fluid Cytology



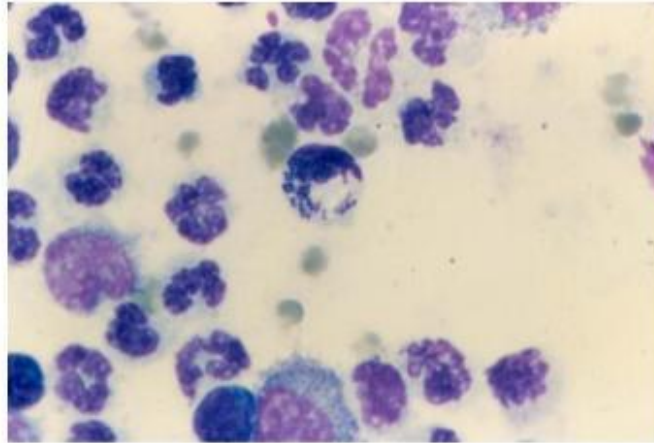

(c) 2003, Angeline Warner, D.V.M., D.Sc.

6.

Chest Tube

Chest Tube



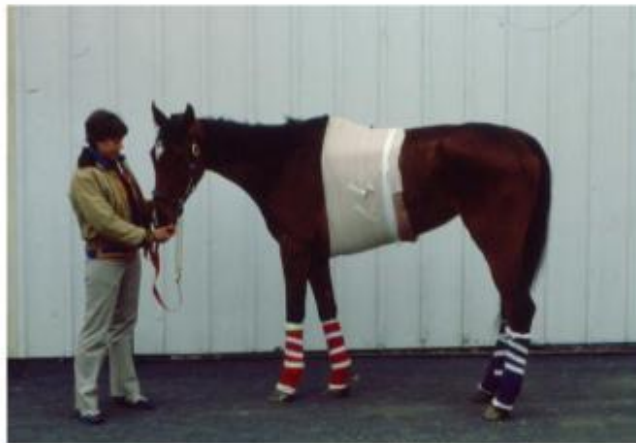

(c) 2003, Angeline Warner, D.V.M., D.Sc.

7.

Thoracic Percussion

Thoracic Percussion



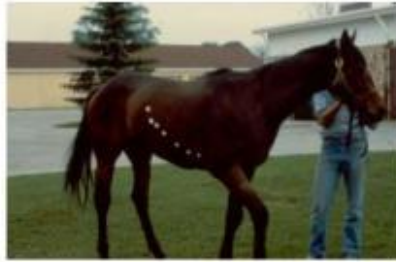

(c) 2003, Angeline Warner, D.V.M., D.Sc.

8.

Mediastinitis

Mediastinitis



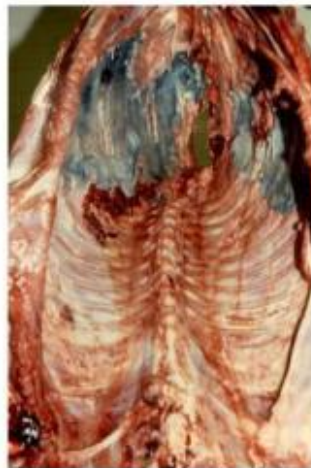

(c) 2003, Angeline Warner, D.V.M., D.Sc.