

1. Congestive Heart Failure

Congestive Heart Failure



(c) 2003, Angeline Warner, D.V.M., D.Sc.

2. Pulmonary Edema

Pulmonary Edema



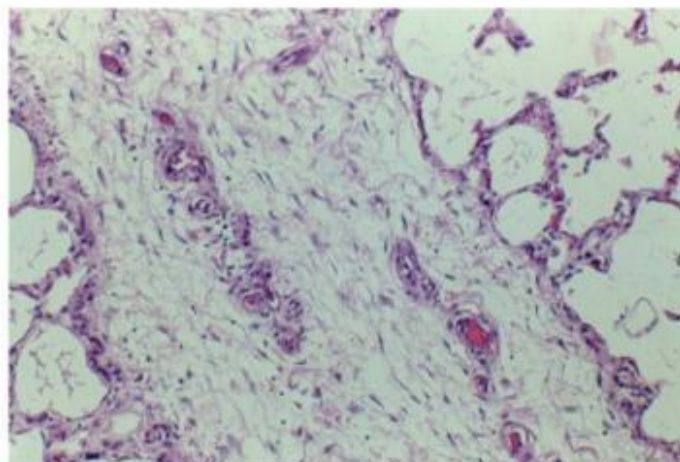

(c) 2003, Angeline Warner, D.V.M., D.Sc.

3. Acute Lung Injury-Hyaline Membranes

Acute Lung Injury-Hyaline Membranes



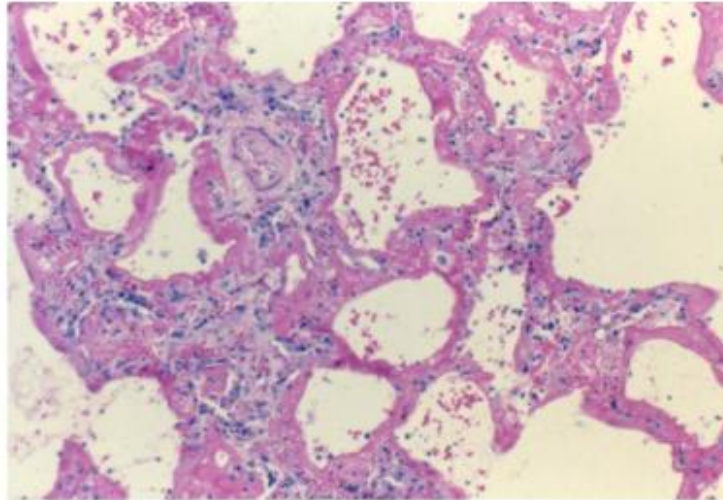

(c) 2003, Angeline Warner, D.V.M., D.Sc.

4. Exercise Induced Pulmonary Hemorrhage

Exercise Induced Pulmonary Hemorrhage



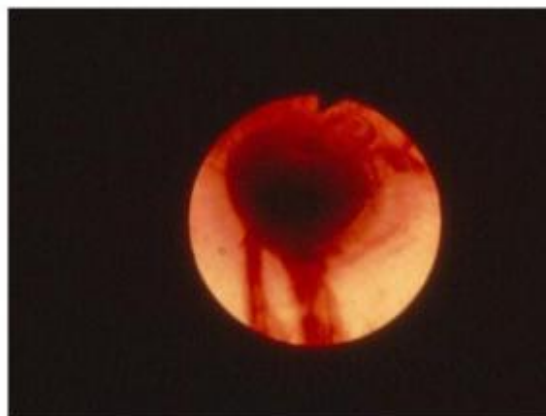

(c) 2003, Angeline Warner, D.V.M., D.Sc.

5. Exercise Induced Pulmonary Hemorrhage

Exercise Induced Pulmonary Hemorrhage



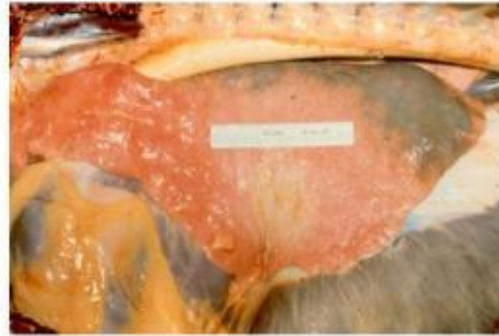

(c) 2003, Angeline Warner, D.V.M., D.Sc.

6. Bovine Septic Thromboembolism

Bovine Septic Thromboembolism



(c) 2003, Angeline Warner, D.V.M., D.Sc.

7. Bovine Septic Thromboembolism

Bovine Septic Thromboembolism



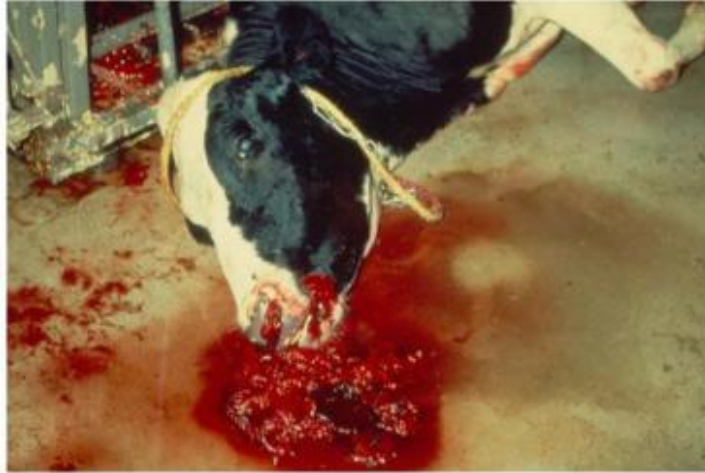

(c) 2003, Angeline Warner, D.V.M., D.Sc.

8. Canine Heartworm Disease

Canine Heartworm Disease



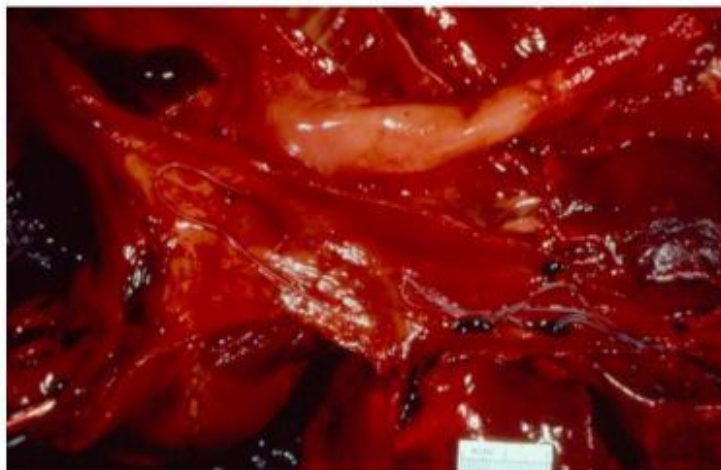

(c) 2003, Angeline Warner, D.V.M., D.Sc.

9. Canine Heartworm Disease+AAs-Intimal Proliferative Changes...

Canine Heartworm Disease Intimal Proliferative Changes



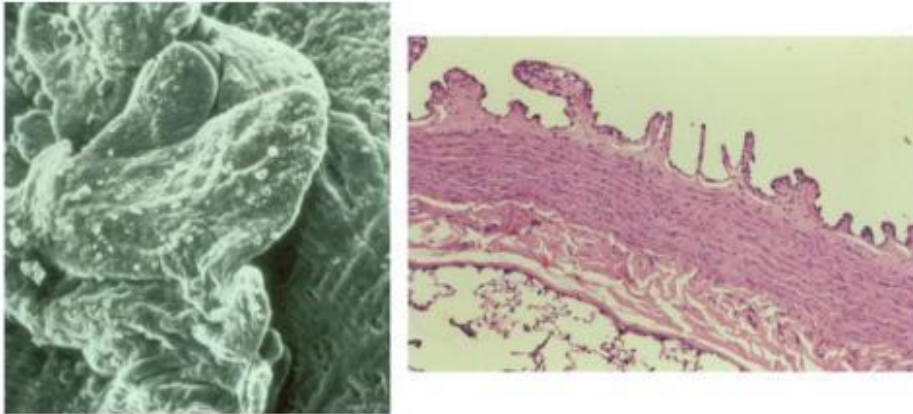

(c) 2003, Angeline Warner, D.V.M., D.Sc.

10. Canine Heartworm Disease+AAs-Intimal Proliferative Changes...

Canine Heartworm Disease Intimal Proliferative Changes



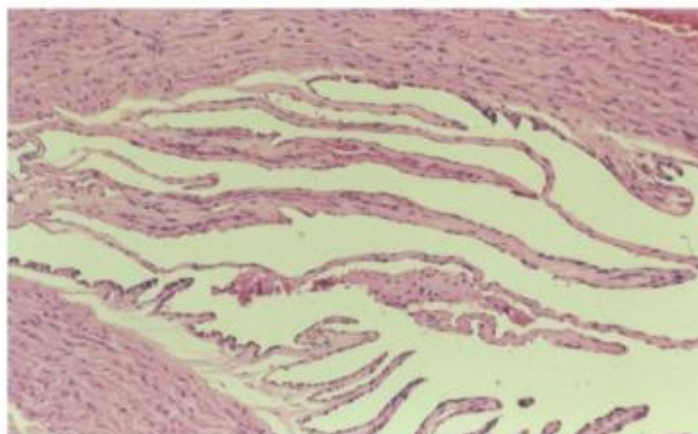

(c) 2003, Angeline Warner, D.V.M., D.Sc.

11. Canine Heartworm Disease+AAs-Thrombotic Lesions

Canine Heartworm Disease Thrombotic Lesions



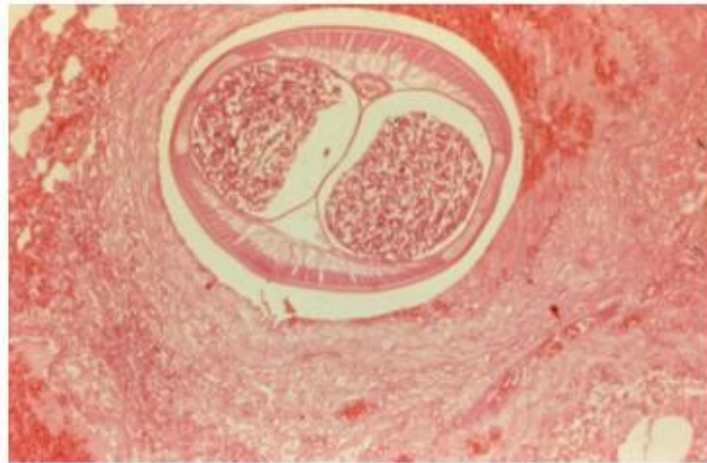

(c) 2003, Angeline Warner, D.V.M., D.Sc.